MODERN RAD<sup>§</sup>OLOGY eBook

# Head and **Neck** Imaging



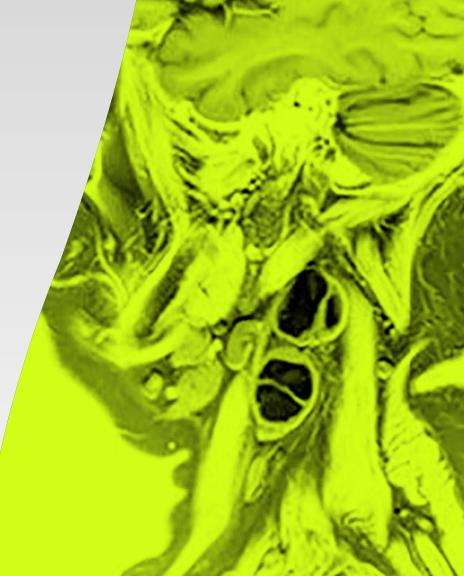

#### **MODERN**RAD<sup>§</sup>OLOGY

# / Preface

*Modern Radiology* is a free educational resource for radiology published online by the European Society of Radiology (ESR). The title of this second, rebranded version reflects the novel didactic concept of the *ESR eBook* with its unique blend of text, images, and schematics in the form of succinct pages, supplemented by clinical imaging cases, Q&A sections and hyperlinks allowing to switch quickly between the different sections of organ-based and more technical chapters, summaries and references.

Its chapters are based on the contributions of over 100 recognised European experts, referring to both general technical and organ-based clinical imaging topics. The new graphical look showing Asklepios with fashionable glasses, symbolises the combination of classical medical teaching with contemporary style education.

Although the initial version of the *ESR eBook* was created to provide basic knowledge for medical students and teachers of undergraduate courses, it has gradually expanded its scope to include more advanced knowledge for readers who wish to 'dig deeper'. As a result, *Modern Radiology* covers also topics of the postgraduate levels of the *European Training Curriculum for Radiology*, thus addressing postgraduate educational needs of residents. In addition, it reflects feedback from medical professionals worldwide who wish to update their knowledge in specific areas of medical imaging and who have already appreciated the depth and clarity of the *ESR eBook* across the basic and more advanced educational levels.

I would like to express my heartfelt thanks to all authors who contributed their time and expertise to this voluntary, nonprofit endeavour as well as Carlo Catalano, Andrea Laghi and András Palkó, who had the initial idea to create an *ESR eBook*, and - finally - to the ESR Office for their technical and administrative support.

*Modern Radiology* embodies a collaborative spirit and unwavering commitment to this fascinating medical discipline which is indispensable for modern patient care. I hope that this *educational* tool may encourage curiosity and critical thinking, contributing to the appreciation of the art and science of radiology across Europe and beyond.

Minerva Becker, Editor



#### CHAPTER OUTLINE:

Anatomy

Anatomical Variants

Diagnostic Imaging Techniques

Inflammatory and Infectious Lesions

Malignant Tumours

**Benign Tumours** 

Trauma

**Congenital Lesions** 

Take-Home Messages

References

# / Copyright and Terms of Use

This work is licensed under a Creative Commons Attribution-NonCommercial-NoDerivatives 4.0 International License.

### You are free to:

Share, copy and redistribute the material in any medium or format

### Under the following terms:

- ATTRIBUTION You must give <u>appropriate</u> credit, provide a link to the license, and **indicate if** changes were made. You may do so in any reasonable manner, but not in any way that suggests the licensor endorses you or your use.
- **NONCOMMERCIAL** You may not use the material for <u>commercial purposes</u>.
- **NO DERIVATIVES** If you remix, transform, or build upon the material, you may not distribute the modified material.

#### How to cite this work:

European Society of Radiology, Edith Vasallo, Emma Tabone, Reuben Grech, Minerva Becker (2025) ESR Modern Radiology eBook:

Head and Neck Imaging. DOI 10.26044/ esr-undergraduate-ebook-11



#### CHAPTER OUTLINE:

Anatomy

Anatomical Variants

Diagnostic Imaging Techniques

Inflammatory and Infectious Lesions

Malignant Tumours

**Benign Tumours** 

Trauma

**Congenital Lesions** 

Take-Home Messages

References





Based on the ESR Curriculum for Radiological Education

# Head and Neck Imaging

AUTHORS

Edith Vassallo<sup>1</sup> | Emma Tabone<sup>1</sup> | Reuben Grech<sup>1</sup> | Minerva Becker<sup>2</sup>

#### AFFILIATION

- <sup>1</sup> Mater Dei Hospital, Malta
- <sup>2</sup> University Hospitals Geneva, University of Geneva, Switzerland



#### CHAPTER OUTLINE:

Anatomy

Anatomical Variants

Diagnostic Imaging Techniques

Inflammatory and Infectious Lesions

Malignant Tumours

**Benign Tumours** 

Trauma

**Congenital Lesions** 

Take-Home Messages

References

Test Your Knowledge

#### <>> HYPERLINK

edith.vassallo@gov.mt reuben.grech@gov.mt emma.tabone.18@um.edu.mt Minerva.Becker@hug.ch

# Chapter Outline

## Anatomy

- / Paranasal Sinuses
- / Pharynx, larynx & oral cavity
- / Salivary Glands
- / Thyroid Gland
- / Lymph Nodes
- / Temporal Bone

## Anatomical Variants

- / Vascular
- / Thyroid
- / Paranasal Sinuses

## Diagnostic Imaging Techniques

- / Conventional X-Ray
- / CT
- / CBCT
- / MRI
- / Ultrasound
- / PET CT

# Inflammatory and Infectious lesions

- / Sinusitis & Complications
- / Tonsillitis & Peri-tonsillar Abscess
- / Sialolithiasis & Sialadenitis Including Autoimmune
- / Lymphadenitis
- Otomastoiditis & Complications

## Malignant Tumours

- / Squamous Cell Carcinoma
- / Other Malignant Tumours
- Lymphoma
- Thyroid Cancer
- Multidisciplinary Tumour Boards

## Benign Tumors

- / Lipoma
- / Schwannoma
- / Paraganglioma
- / Pleomorphic Adenoma

## Trauma

- / Temporal Bone
- / Larynx

## **Congenital Lesions**

- Branchial Cleft Cysts
- / Thyroglossal Duct Cysts
- Take-Home Messages
- References
- Test Your Knowledge

## CHAPTER OUTLINE:

and **Neck** Imaging

Head

#### Anatomy

Anatomical Variants

Diagnostic Imaging Techniques

Inflammatory and Infectious Lesions

**Malignant Tumours** 

**Benign Tumours** 

Trauma

**Congenital Lesions** 

Take-Home Messages

References

Head and Neck Imaging

#### CHAPTER OUTLINE:

#### Anatomy

Anatomical Variants

Diagnostic Imaging Techniques

Inflammatory and Infectious Lesions

Malignant Tumours

**Benign Tumours** 

Trauma

**Congenital Lesions** 

Take-Home Messages

References

Test Your Knowledge

# / Anatomy

# / Paranasal Sinuses

These are air-containing sacs communicating with the nasal cavity through narrow, and easily occluded, openings. The maxillary and sphenoid sinuses are present in a rudimentary state at birth. The rest develop by the 8th year of life. All are fully formed at adolescence.

**Frontal sinuses (Figs. 1 and 2):** contained in the frontal bone. They vary greatly in size. Occasionally, one or both may be absent. Their posterosuperior wall lies adjacent to the frontal lobe of the brain. Their floor

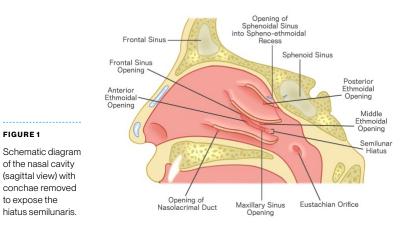

abuts the ethmoid air cells, the roof of the nasal fossa and the orbit. They drain into the frontal recess, an opening at its inferior aspect and finally drains into the middle meatus via the hiatus semilunaris (**Figs. 1 and 2**). The latter is an opening located in the lateral wall of the nasal cavity (see figure below).

#### FIGURE 2

Sagittal reformatted CT image. The frontal sinus drains into the middle meatus via the frontal recess and then hiatus semilunaris (outlined in white). The latter is an opening located in the lateral wall of the nasal cavity.

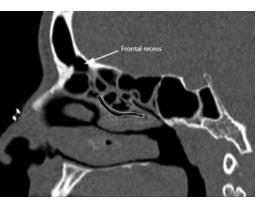

#### MODERN RADIOLOGY



#### CHAPTER OUTLINE:

#### Anatomy

/ Paranasal Sinuses

Anatomical Variants

Diagnostic Imaging Techniques

Inflammatory and Infectious Lesions

Malignant Tumours

**Benign Tumours** 

Trauma

**Congenital Lesions** 

Take-Home Messages

References

#### <=> CORE KNOWLEDGE

Maxillary sinuses (Figs. 3, 4 and 5): pyramidal shaped sinus occupying the cavity of the maxilla. The medial wall forms part of the lateral face of the nasal cavity and carries the inferior concha. Above this concha is the opening of the maxillary sinus into the middle meatus in the hiatus semilunaris. Ostiomeatal unit (Fig. 4 and 5): This is a very important anatomical region as it allows drainage of the frontal, anterior ethmoid and maxillary sinuses. It is composed of the superomedial maxillary sinus, maxillary infundibulum, uncinate process, ethmoid bulla, hiatus semilunaris.



#### CHAPTER OUTLINE:

Anatomy

/ Paranasal Sinuses

Anatomical Variants

Diagnostic Imaging Techniques

Inflammatory and Infectious Lesions

Malignant Tumours

**Benign Tumours** 

Trauma

**Congenital Lesions** 

Take-Home Messages

References

Test Your Knowledge

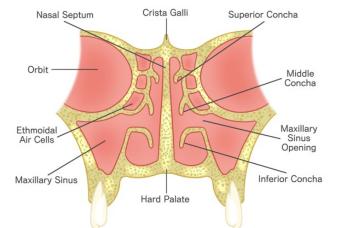

# hte process semilunaris ary infundibulum et urbinate rt urbinate

#### FIGURE 3

Schematic diagram of the nasal cavity, maxillary sinus and ethmoid sinuses (coronal view).

Coronal CT reformatted image showing the components of the ostiomeatal unit/ complex. Maxillary sinuses (large asterisks). Ethmoid sinuses (small asterisks).

**FIGURE 4** 

9

#### **MODERN**RAD<sup>§</sup>OLOGY

#### <=> CORE KNOWLEDGE

The **infraorbital nerve** lies in a groove which bulges into the roof of the sinus (**Fig. 5**). The floor of the sinus carries the roots of the upper premolar and molar teeth. The floor of the sinus corresponds therefore to the alveolar ridge of the maxilla, not the floor of the nasal cavity.

Ethmoid sinuses: group of 8-10 air cells within the lateral mass of the ethmoid lying between the side-walls of the upper nasal cavity and the orbits (Figs. 4 and 5). Superiorly, they lie on each side of the cribriform plate and are located below the frontal lobe of the brain. They drain into the superior and middle meatus.

**Sphenoid sinuses:** lie within the body of the sphenoid bone on either side of the midline (**Fig. 5**). They vary in size and may extend laterally into the greater wing of the sphenoid bone or backwards into the basal part of the occipital bone. They drain into the nasal cavity above the superior concha via the sphenoethmoidal recess.

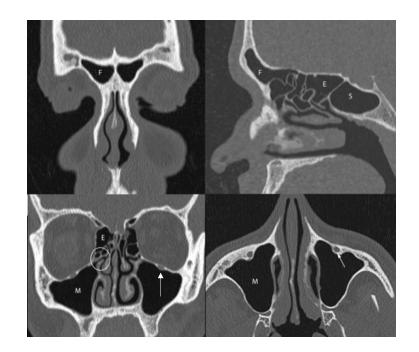

#### FIGURE 5

Multiplanar reformatted CT images of the paranasal sinuses demonstrating the frontal (**F**), ethmoid (**E**), maxillary (**M**) and sphenoid (**S**) sinuses. The ostiomeatal complex is indicated by a circle. Infraorbital nerve (arrow).



#### CHAPTER OUTLINE:

Anatomy

/ Paranasal Sinuses

**Anatomical Variants** 

Diagnostic Imaging Techniques

Inflammatory and Infectious Lesions

Malignant Tumours

**Benign Tumours** 

Trauma

**Congenital Lesions** 

Take-Home Messages

References

# / Pharynx, Larynx & Oral Cavity

## / Pharynx

**Pharynx:** Is a musculofascial tube extending from the skull base to the oesophagus. It is made up of three portions (**Figs. 6 and 7**):

- Nasopharynx (NP) situated behind the nasal fossae and above the soft palate. It is directly continuous anteriorly with the nasal cavity.
- Oropharynx lying behind the mouth, situated between the soft palate and the base of the tongue (it includes the uvula). It forms part of the upper respiratory tract and the gastrointestinal tract. On axial images, the C1/C2 junction is generally accepted as the level of demarcation between NP and oropharynx (Dubrulle et al. 2007).
- Hypopharynx (also called laryngopharynx) – lies behind the larynx. It is the inferior continuation of the oropharynx.

#### FIGURE 6

Schematic diagram of the pharynx and its subdivisions into nasopharynx, oropharynx and laryngopharynx.

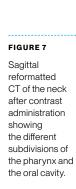

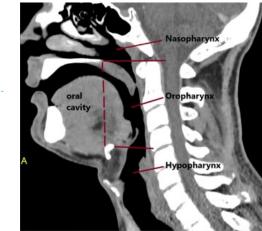



#### CHAPTER OUTLINE:

#### Anatomy

Nasopharvnx

Oropharvnx

Laryngopharynx

/ Pharynx, Larynx & Oral Cavity

**Anatomical Variants** 

Diagnostic Imaging Techniques

Inflammatory and Infectious Lesions

Malignant Tumours

**Benign Tumours** 

Trauma

**Congenital Lesions** 

Take-Home Messages

References

FIGURE 8

The **nasopharynx** (NP) is an inverted J-shaped muscular aponeurotic sling suspended from the central skull base (Teresi et al. 1987).

Superior border: basisphenoid and clivus; Inferior border: lower border of the soft palate (C1); Anterior border: nasal choane; Posterior border: retropharyngeal space and prevertebral space; Lateral border: parapharyngeal space (pharyngobasilar membrane). See **Fig. 8**.

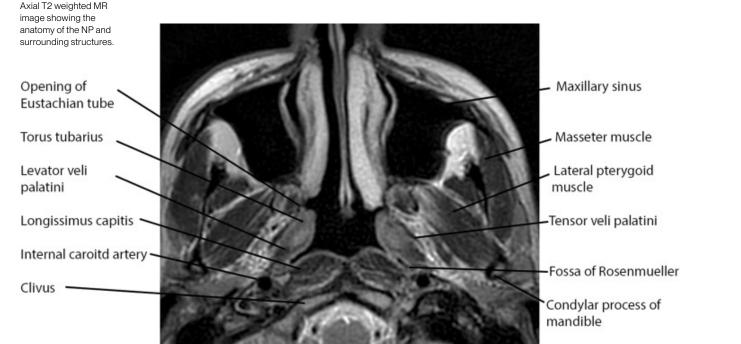

#### **MODERN**RAD<sup>§</sup>OLOGY



#### CHAPTER OUTLINE:

#### Anatomy

/ Pharynx, Larynx & Oral Cavity

**Anatomical Variants** 

Diagnostic Imaging Techniques

Inflammatory and Infectious Lesions

**Malignant Tumours** 

Benign Tumours

Trauma

**Congenital Lesions** 

Take-Home Messages

References

The nasopharynx (Figs. 6, 7 and 9) Is the portion of the pharynx between the nasopharynx above and hypopharynx below. Boundaries: superiorly level of the soft palate, inferiorly level of hyoid bone or tip of epiglottis and laterally tonsillar fossae The oropharynx includes the base of the tongue (posterior third) and the lingual tonsils, the palatine tonsils, the inferior surface of the soft palate, the uvula, the valleculae and posterior pharyngeal wall.

#### MODERN RADIOLOGY

Head and Neck Imaging

#### CHAPTER OUTLINE:

#### Anatomy

 Pharynx, Larynx & Oral Cavity

**Anatomical Variants** 

Diagnostic Imaging Techniques

Inflammatory and Infectious Lesions

Malignant Tumours

**Benign Tumours** 

Trauma

**Congenital Lesions** 

Take-Home Messages

References

Test Your Knowledge

13

#### FIGURE 9

Axial T2W MR Images at the level of the oropharynx. At the inferior margin of the oropharynx, the free margin of epiglottis, glossoepiglottic fold, and pharyngoepiglottic fold are seen.

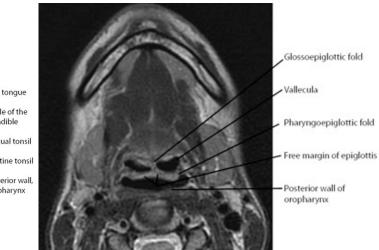

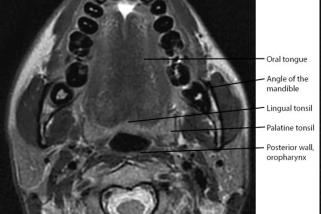

#### **CORE KNOWLEDGE** <=>

The hypopharynx is a mucosa-lined, muscular tube which is located posterior to the larynx, medial to the carotid spaces bilaterally, and ventral to the retropharyngeal space (Figs. 6, 7 and 10).

The hypopharynx begins as the continuation of the oropharynx at the pharyngoepiglottic fold (which is at the level of the hyoid bone) and extends inferiorly to the level of the inferior aspect of the cricoid

Hvoid bone

cartilage, from where it continues as the cervical esophagus. The hypopharynx has three subsites: the pyriform sinuses, the posterior wall and the retro-cricoid portion.

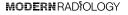



#### CHAPTER OUTLINE:

#### Anatomy

/ Pharynx, Larynx & **Oral Cavity** 

Anatomical Variants

**Diagnostic Imaging** Techniques

Inflammatory and Infectious Lesions

Malignant Tumours

**Benign Tumours** 

Trauma

**Congenital Lesions** 

Take-Home Messages

References

Test Your Knowledge

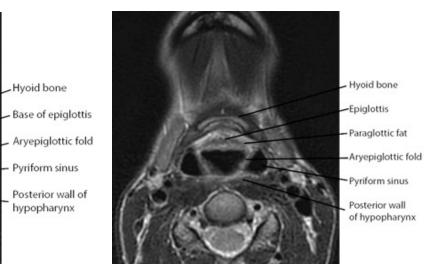

FIGURE 10

Axial T2W MR images show the most cranial portions of the hypopharynx. The aryepiglottic folds separate the funnel-shaped vestibule of the larvnx (asterisk) from the piriform sinuses.

14

## / Larynx

Larynx (Fig. 11): is an inferior continuation of the oropharynx. It extends from the epiglottis to the inferior aspect of the cricoid cartilage. Inferiorly, it continues as the cervical trachea. The larynx is part of the upper respiratory tract.

The larynx consists of the laryngeal cartilages (thyroid, cricoid, arytenoids and epiglottis, which make up the laryngeal skeleton), the false cords and the true vocal cords with the mucosa overlying them, as well as ligaments and muscles holding these structures together.

The larynx has three subsites: the supraglottis, the glottis and the subglottis (Figs. 12-14).

Anteriorly to the larynx are the strap muscles, posteriorly, the oesophagus and the hypopharynx, superiorly the hyoid bone and inferiorly the trachea.

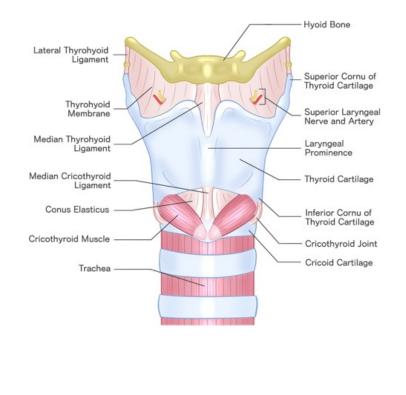

#### **MODERN**RAD<sup>§</sup>OLOGY



#### CHAPTER OUTLINE:

#### Anatomy

 Pharynx, Larynx & Oral Cavity

**Anatomical Variants** 

Diagnostic Imaging Techniques

Inflammatory and Infectious Lesions

Malignant Tumours

**Benign Tumours** 

Trauma

**Congenital Lesions** 

Take-Home Messages

References

Test Your Knowledge

#### FIGURE 11

Schematic drawing of the larynx (anterior view).

Supraglottis (Fig. 12): extends from the tip of the epiglottis to the laryngeal ventricle and consists of the following:

- Epiglottis with the suprahyoid and infrahyoid portions
- Pre-epiglottic and paraglottic space
- Arytenoid cartilages
- Aryepiglottic folds
- False vocal cords

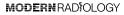

And Neck

#### CHAPTER OUTLINE:

#### Anatomy

/ Pharynx, Larynx & Oral Cavity

**Anatomical Variants** 

Diagnostic Imaging Techniques

Inflammatory and Infectious Lesions

Malignant Tumours

Benign Tumours

Trauma

**Congenital Lesions** 

Take-Home Messages

References

Test Your Knowledge

#### Axial contrast enhanced CT images at the level of the supraglottis.

FIGURE 12

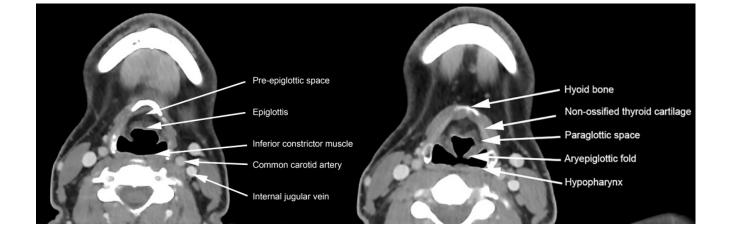

MODERN RAD<sup>\$</sup>OLOGY

**Glottis (Fig. 13):** Anatomic subsite of larynx between supraglottis and subglottis. It comprises:

- True vocal cords
- Anterior commissure
- Posterior commissure

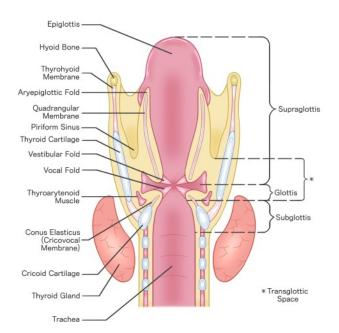

The glottis is bound superiorly by upper surface of true vocal cord and laterally by the paired paraglottic spaces. Inferiorly, it extends 1cm below the upper surface of the true vocal cords.

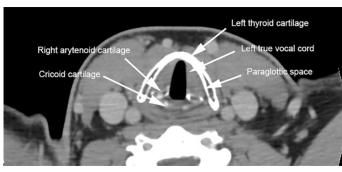

#### FIGURE 13

Schematic drawing of the inner structures of the larynx (coronal view) and axial contrast enhanced CT image at the level of the glottis. This CT image was obtained in quiet breathing (abducted vocal cords).



#### CHAPTER OUTLINE:

#### Anatomy

/ Pharynx, Larynx & Oral Cavity

**Anatomical Variants** 

Diagnostic Imaging Techniques

Inflammatory and Infectious Lesions

Malignant Tumours

**Benign Tumours** 

Trauma

**Congenital Lesions** 

Take-Home Messages

References

Test Your Knowledge

### 17

#### **MODERN**RAD<sup>§</sup>OLOGY

#### Subglottis (Fig. 14): Extends from inferior surface of true vocal cords to the inferior surface of cricoid cartilage.



#### CHAPTER OUTLINE:

#### Anatomy

/ Pharynx, Larynx & Oral Cavity

**Anatomical Variants** 

Diagnostic Imaging Techniques

Inflammatory and Infectious Lesions

Malignant Tumours

Benign Tumours

Trauma

**Congenital Lesions** 

Take-Home Messages

References

Test Your Knowledge

Epiglottis -Hyoid Bone -Thyrohyoid Membrane Aryepiglottic Fold Quadrangular Membrane Supraglottis Piriform Sinus -Thyroid Cartilage -Vestibular Fold -Vocal Fold -Thyroarytenoid Glottis Muscle Subglottis Conus Elasticus (Cricovocal Membrane) Cricoid Cartilage \* Transglottic Thyroid Gland Space Trachea

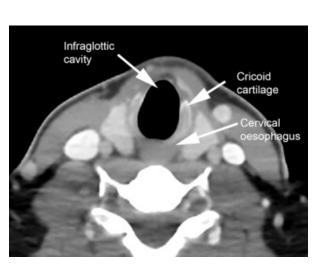

#### FIGURE 14

Schematic drawing of the inner structures of the larynx (coronal view) and axial contrast enhanced CT image at the level of the subglottis (also called infraglottis).

18

## / Oral Cavity

Oral cavity (Fig. 15): also referred to as the mouth is directly continuous with the oropharynx posteriorly.

It is made of the following anatomical structures:

- / upper and lower lip
- / buccal mucosa (cheek)
- / upper and lower alveolar ridge (gums)
- / hard palate
- / anterior two thirds of the tongue
- floor of mouth (includes oral cavity mucosa lining the floor of mouth and mylohyoid sling)
- retromolar trigone (mucosal surface behind the lower third molar tooth)

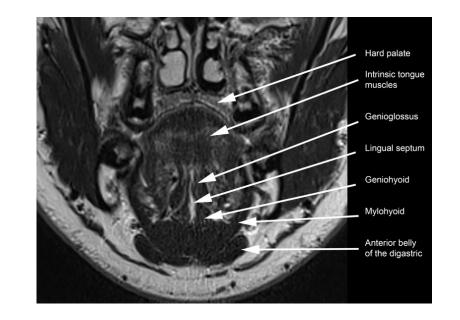

#### FIGURE 15

Coronal T2W MR image of the oral cavity.



#### CHAPTER OUTLINE:

#### Anatomy

/ Pharynx, Larynx & Oral Cavity

**Anatomical Variants** 

Diagnostic Imaging Techniques

Inflammatory and Infectious Lesions

Malignant Tumours

**Benign Tumours** 

Trauma

**Congenital Lesions** 

Take-Home Messages

References

# / Parotid, Submandibular & Sublingual Glands

## / Parotid Gland

Parotid gland (Figs. 16 and 17): It is the largest salivary gland in the body. It is composed of adipose and glandular tissue in nearly equal portions.

Is located posterolateral to the ascending ramus of the mandible, masseter and medial pterygoid

muscle and lateral to the common carotid artery (CCA) and internal jugular vein (IJV).

It contains the facial nerve, auriculotemporal branches of the mandibular nerve (CN V3), lymph nodes, the external carotid artery and retromandibular vein. The parotid duct (Stenson's duct) opens into the mouth on a small papilla, opposite the upper 2<sup>nd</sup> molar tooth.

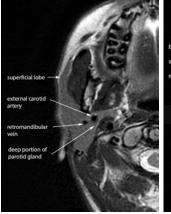

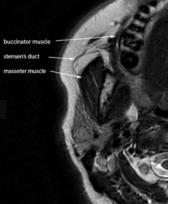

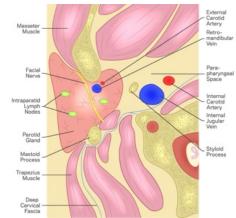

### Head and Neck

MODERN RADIOLOGY

#### CHAPTER OUTLINE:

#### Anatomy

/ Salivary Glands

Anatomical Variants

Techniques

Infectious Lesions

Malignant Tumours

**Benian Tumours** 

Trauma

FIGURE 16

Axial T2W MR

images at the

parotid gland

illustration of

the pertinent

anatomic

aland.

level of the right

and a schematic

structures within and surrounding the left parotid

**Congenital Lesions** 

Take-Home Messages

References

Test Your Knowledge

# Imaging

**Diagnostic Imaging** 

Inflammatory and

20

#### MODERN RADIOLOGY

#### Parotid Gland:

It develops before the submandibular and sublingual glands but is the last to encapsulate.



#### <!> ATTENTION

Explains why lymph nodes occur in the parotid gland but not in the other salivary glands.

This unique feature of the parotid gland has implications > predilection to develop lymphatic pathology.

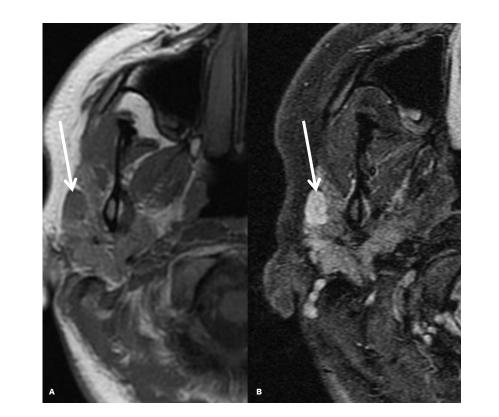

#### **FIGURE 17**

Axial T1W MR image (A) and corresponding contrast-enhanced fat saturated T1 weighted (T1W FS + C) image (B) show a slightly enlarged, enhancing lymph node (arrows) in the right parotid gland. Histology revealed follicular lymphoma.



#### CHAPTER OUTLINE:

Anatomy

/ Salivary Glands

Anatomical Variants

Diagnostic Imaging Techniques

Inflammatory and Infectious Lesions

Malignant Tumours

**Benign Tumours** 

Trauma

**Congenital Lesions** 

Take-Home Messages

References

#### **MODERN**RAD<sup>§</sup>OLOGY

## / Submandibular and Sublingual Glands

Submandibular glands (Fig. 18): are paired glands located behind and below the ascending ramus of the mandible. They secrete mixed serous and mucous saliva that is excreted into the oral cavity via the submandibular duct (Wharton's duct) that connects the gland to the floor of mouth.

Sublingual glands (Fig. 18): are the smallest of the three major salivary glands. They are situated deep to the body of the mandible in the sublingual space. They are composed of a major sublingual gland and 8–30 small minor sublingual glands. The sublingual duct (duct of Bartholin) drains the major sublingual gland into Wharton's duct. Multiple tiny ducts of Rivinus drain the minor sublingual glands into the floor of the mouth.

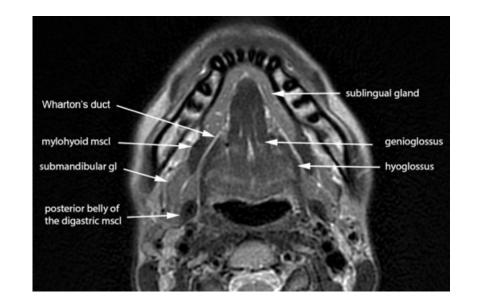

#### FIGURE 18

Axial T2W image shows both the sublingual and submandibular glands.



#### CHAPTER OUTLINE:

#### Anatomy

/ Salivary Glands

**Anatomical Variants** 

Diagnostic Imaging Techniques

Inflammatory and Infectious Lesions

Malignant Tumours

**Benign Tumours** 

Trauma

**Congenital Lesions** 

Take-Home Messages

References

# / Thyroid Gland

The thyroid gland (Fig. 19) is a single midline endocrine organ in the anterior neck responsible for thyroid hormone production. It extends from C5 to T1 and lies anterior to the thyroid and cricoid cartilages of the larynx and the first five or six tracheal rings.

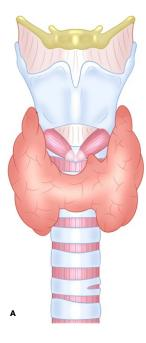

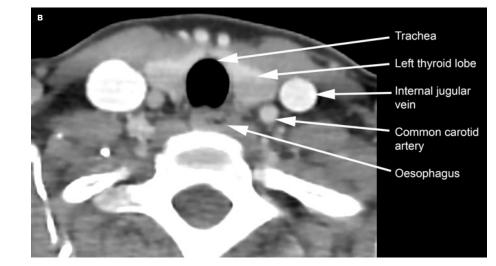

Anatomy

/ Thyroid Gland

CHAPTER OUTLINE:

Head and Neck Imaging

Anatomical Variants

Diagnostic Imaging Techniques

Inflammatory and Infectious Lesions

Malignant Tumours

**Benign Tumours** 

Trauma

**Congenital Lesions** 

Take-Home Messages

References

Test Your Knowledge

#### FIGURE 19

Schematic illustration of the thyroid gland location and anatomy (A). Normal anatomy of the thyroid gland as depicted on an axial contrast-enhanced CT image at the level of the cervical trachea (B).

## MODERN RADYOLOGY

Thyroid gland (Fig. 20): is butterfly-shaped and is composed of two lobes, each with a superior and inferior pole. These lobes are connected in the midline via a narrow isthmus which is adherent to the 2<sup>nd</sup> to 4<sup>th</sup> tracheal rings.

The parathyroid glands lie posteromedially and are sometimes intracapsular. The thyroid gland is related to the strap muscles anteriorly, and to the thyroid cartilage, cricoid cartilage and trachea posteriorly. Posteromedially, it abuts the tracheo-esophageal groove (containing lymph nodes, the recurrent laryngeal nerve and the parathyroid glands), whilst posterolaterally it is related to the common carotid artery and internal jugular vein.

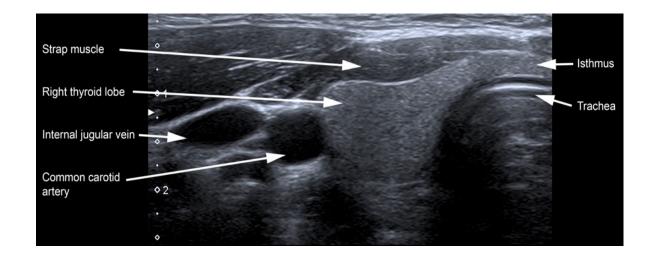

#### MODERN RADIOLOGY



#### CHAPTER OUTLINE:

Anatomy

/ Thyroid Gland

Anatomical Variants

Diagnostic Imaging Techniques

Inflammatory and Infectious Lesions

Malignant Tumours

Benign Tumours

Trauma

**Congenital Lesions** 

Take-Home Messages

References

Test Your Knowledge

#### FIGURE 20

Axial ultrasound image illustrating the normal anatomy of the thyroid gland. Note that the normal gland has a slightly higher echogenicity compared to the strap muscles.

#### MODERN RADIOLOGY

/ Lymph Nodes

There are several groups of lymph nodes in the neck divided according to their location (**Fig. 21**) as follows:

Submental/level IA: anteromedial between the anterior bellies of both digastric muscles

Submandibular/level IB: posterolateral to the anterior belly of the digastric muscles

#### Upper internal jugular (deep cervical) chain/level II:

- / Cranio-caudal extent: from the base of the skull at the jugular fossa to the inferior border of the hyoid bone.
- Antero-posterior extent: From the posterior border of the submandibular gland to the posterior border of the sternocleidomastoid muscle.
- Medial extent: to the medial border of the internal carotid artery.

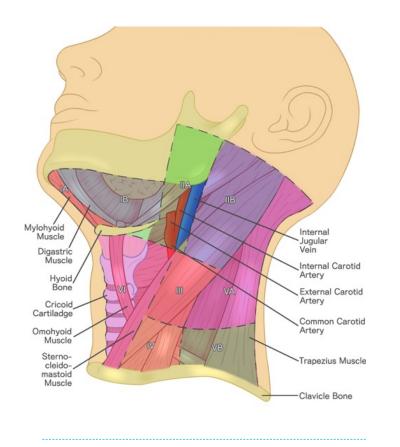

#### FIGURE 21

Schematic diagram demonstrating the cervical lymph node levels in relation to important anatomical landmarks.



#### CHAPTER OUTLINE:

#### Anatomy

/ Lymph Nodes

Anatomical Variants

Diagnostic Imaging Techniques

Inflammatory and Infectious Lesions

**Malignant Tumours** 

**Benign Tumours** 

Trauma

**Congenital Lesions** 

Take-Home Messages

References



#### Middle internal jugular (deep cervical) chain/level III:

- Cranio-caudal extent: from the inferior border of the hyoid bone to the inferior border of the cricoid cartilage.
- Antero-posterior extent: from the anterior border of the sternocleidomastoid muscle to the posterior border of the sternocleidomastoid muscle.
- Medial extent: to the medial border of the common carotid artery.

#### Lower internal jugular (deep cervical) chain/level IV:

- Cranio-caudal extent: from the inferior border of the cricoid cartilage to the level of the clavicle.
- Antero-posterior extent: from the anterior border of the sternocleidomastoid to the posterolateral edge of the sternocleidomastoid muscle and lateral edge of the anterior scalene muscle.
- Medial extent: to the medial border of the common carotid artery. This includes the supraclavicular nodes including Virchow node.

#### Posterior triangle/level V:

- Cranio-caudal extent: from the level of the skull base at the apex of the convergence of sternocleidomastoid and trapezius muscles to the level of the clavicle.
- / Antero-posterior extent: from the posterior border of the sternocleidomastoid muscle to the anterior border of the trapezius muscle.

#### Central (anterior) compartment/level VI:

- / Cranio-caudal extent: from the inferior border of hyoid bone to the superior border of manubrium (suprasternal notch).
- Antero-posterior extent: from the the platysma muscle, to the trachea (medially) and prevertebral muscles (laterally).
- / Lateral extent: to the medial borders of both common carotid arteries.





#### CHAPTER OUTLINE:

#### Anatomy

/ Lymph Nodes

Anatomical Variants

Diagnostic Imaging Techniques

Inflammatory and Infectious Lesions

Malignant Tumours

**Benign Tumours** 

Trauma

**Congenital Lesions** 

Take-Home Messages

References

# / Temporal Bones

The temporal bone is composed of four parts (Fig. 22):

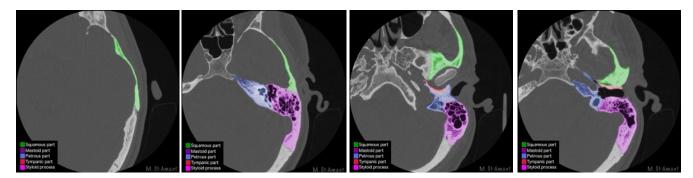

Squamous part (temporal squama): forms the lateral wall of the middle cranial fossa and is separated from the parietal bone by the squamosal suture. Its zygomatic process contributes to the zygomatic arch and the squamosal portion bears the mandibular fossa. This together with the petrous portion of the temporal bone forms the bony portion of the Eustachian tube. Petrous portion: this is divided into the petrous apex and base. The petrous apex articulates with the posterior part of the greater wing of the sphenoid and basilar occiput. It also houses the internal carotid artery. The base directly fuses with the squamous and mastoid portions. It houses the otic capsule or bony labyrinth which surrounds the membranous labyrinth of the inner ear (cochlea, vestibule, semicircular canals).

Tympanic portion: is situated inferior to the squamous part and in front of the mastoid bone. Its anterior surface forms the posterior part of the mandibular fossa. Anteriorly it is continuous with the squamous part of the temporal bone. Mastoid portion: is usually considered a separate entity but it is formed by both the squamous and petrous parts. It is the posterior component of the temporal bone. The inferior conical part is called the mastoid process. The styloid process passes inferiorly from the base of the petrous bone and the stylomastoid foramen lies behind the styloid process transmitting the facial nerve.

#### **MODERN**RAD<sup>§</sup>OLOGY



#### CHAPTER OUTLINE:

#### Anatomy

/ Temporal Bones

Anatomical Variants

Diagnostic Imaging Techniques

Inflammatory and Infectious Lesions

Malignant Tumours

**Benign Tumours** 

Trauma

**Congenital Lesions** 

Take-Home Messages

References

Test Your Knowledge

#### **FIGURE 22**

Axial CT images of the normal temporal bone. Case courtesy of Maxime St-Amant, https://radiopaedia.org/?lang=us">Radiopaedia.org/?lang=us"</rdi>

The temporal bone can also be divided into three otologic regions: the outer ear, the middle ear and the inner ear (Figs. 23-29).

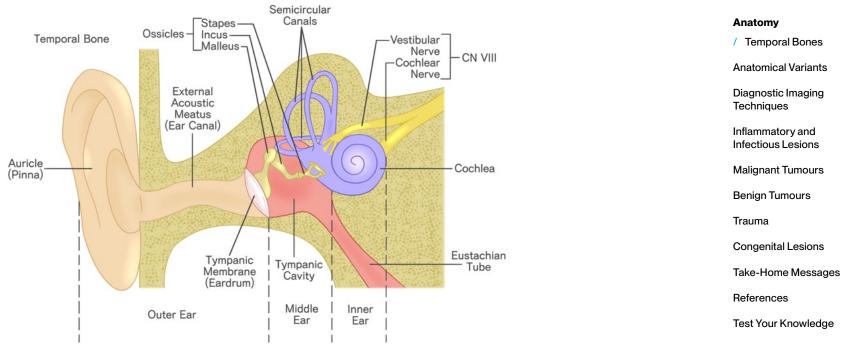

#### FIGURE 23

Schematic drawing of the three otologic temporal bone regions.



#### CHAPTER OUTLINE:

Imaging

Head and Neck

- **External auditory canal:** It is usually 2.5cm long and S-shaped. The lateral third is bound by a fibrocartilaginous tube continuous with the external ear. The medial two thirds is surrounded by bone and arises from the tympanic and squamous portions of the temporal bone.
- Middle ear also known as tympanic cavity: this is an air-filled compartment in the petrous temporal bone, separated from the external ear by the tympanic membrane and from the inner ear by the medial wall of the tympanic cavity. It contains the auditory ossicles.

/ Inner ear and internal auditory canal: The inner ear refers to the bony labyrinth, the membranous labyrinth and their contents. It is divided into three parts, the cochlea, vestibule and semicircular canals.

**Figures 24 A-C** illustrate the normal anatomy of the main anatomic structures of the peripheral auditory apparatus.

#### FIGURE 24

A-C. Axial high-resolution CT slices of the temporal bone. External auditory canal (white asterisk), tympanic membrane (white arrow), middle ear (green asterisk), internal carotid artery (red asterisk),

internal iuqular vein (blue asterisk). malleus (red arrows) incus (orange arrows). stapes (velow arrow), cochlea (pink arrows). vestibule (purple asterisks). semicircular canals (dark blue arrows), mastoid air cells (green asterisks), internal auditory canal (pink asterisk).

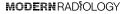

And Neck

#### CHAPTER OUTLINE:

#### Anatomy

/ Temporal Bones

**Anatomical Variants** 

Diagnostic Imaging Techniques

Inflammatory and Infectious Lesions

Malignant Tumours

**Benign Tumours** 

Trauma

**Congenital Lesions** 

Take-Home Messages

References

Test Your Knowledge

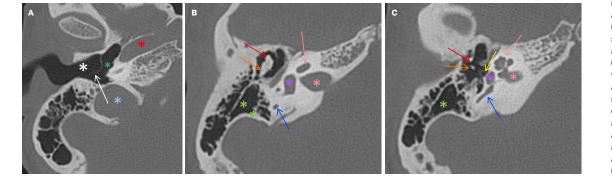

29

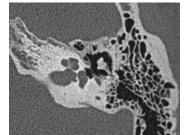

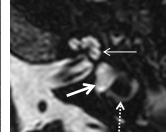

#### **FIGURE 25**

High resolution CT: depicts the anatomy of the bony labyrinth in exquisite detail.

High resolution MRI. This is a dedicated nerve sequence demonstrating the inner ear. The high signal in the cochlea (arrow), vestibule (thick arrow) and lateral semicircular canal (dashed arrow) s is mainly due to the perilymph.

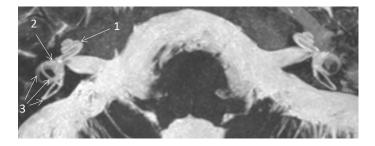

**FIGURE 26** 

#### **FIGURE 28**

Volume rendered axial T2 sequence (Maximum Intensity Projection, MIP) clearly depicts of the vestibulocochlear apparatus, which is divided into three parts: cochlea (1), vestibule (2), semicircular canals (3).

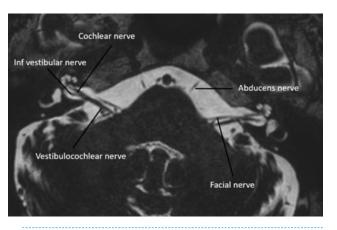

#### **FIGURE 27**

The Internal auditory canal contains the vestibulocochlear nerve which supplies the vestibulocochlear apparatus.

#### <!> ATTENTION

**MRI** is the imaging technique of choice for the assessment of the inner as it depicts its anatomy in exquisite detail (Figs. 26-29).

**High resolution CT** is indicated for the assessment of the middle ear in the context of trauma or inflammatory conditions to look for any fluid in the tympanic cavity and mastoid air cells, and to assess the integrity of the ossicular chain and walls of the middle ear.



#### CHAPTER OUTLINE:

#### Anatomy

/ Temporal Bones

Anatomical Variants

Diagnostic Imaging Techniques

Inflammatory and Infectious Lesions

Malignant Tumours

**Benign Tumours** 

Trauma

**Congenital Lesions** 

Take-Home Messages

References



#### CHAPTER OUTLINE:



/ Temporal Bones

**Anatomical Variants** 

Diagnostic Imaging Techniques

Inflammatory and Infectious Lesions

Malignant Tumours

**Benign Tumours** 

Trauma

**Congenital Lesions** 

Take-Home Messages

References

Test Your Knowledge

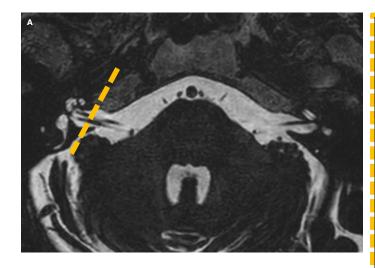

#### **FIGURE 29**

Axial image of a high-resolution T2W sequence through the internal auditory canal (A) with the corresponding sagittal oblique reformatted image (B) obtained at this level (plane marked by the dotted yellow line within the internal auditory meatus). The sagittal oblique reformatted image shows the normal position of the facial nerve, cochlear nerve, and superior and inferior vestibular nerves. Note that the facial nerve lies superiorly (thumbs up sign) and the cochlear nerve lies below it (thumbs down sign). The superior and inferior vestibular nerves lie posteriorly to the facial and cochlear nerves, respectively.

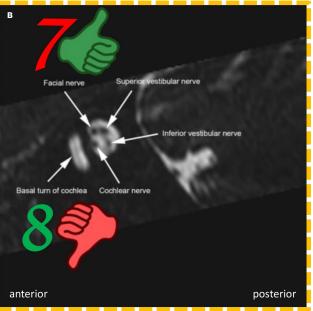

Head and Neck Imaging

#### CHAPTER OUTLINE:

Anatomy

#### **Anatomical Variants**

Diagnostic Imaging Techniques

Inflammatory and Infectious Lesions

Malignant Tumours

**Benign Tumours** 

Trauma

**Congenital Lesions** 

Take-Home Messages

References

Test Your Knowledge

# / Anatomical Variants

#### <=> CORE KNOWLEDGE

# / Vascular

Aberrant right subclavian artery (Fig. 30) also known as arteria lusoria: is the commonest aortic arch anomaly with an estimated incidence of 0.5-2%. If there is a retro-oesophageal course, it can get compressed between the oesophagus and the vertebrae. Arteria lusoria is often asymptomatic but about 10% of people may complain of dysphagia.

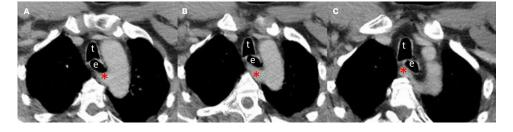

FIGURE 30

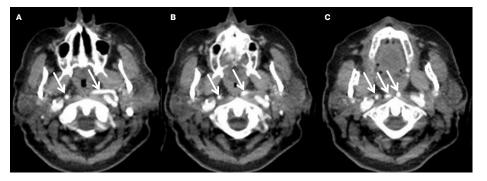

FIGURE 31

Axial contrast enhanced CT images (A-C) depict a retropharyngeal course of the internal carotid arteries (arrows), which almost come to lie next to each other in (c), sometimes referred to as "kissing carotids".

#### Medialised course of the internal carotid artery (Fig. 31): this case demonstrates bilateral tortuous medialised internal carotid arteries known as "kissing carotids". This must not be confused with a submucosal pharyngeal mass as biopsy here could result in life-threatening haemorrhage. This vascular anomaly also poses surgical risk during a tonsillectomy. Damage to the ICA during tonsillectomy was first described in the 1780s.

Axial CT images (A)-(C) depict an arteria lusoria (asterisk). Trachea (t). Esophagus (e).



#### CHAPTER OUTLINE:

Anatomy

**Anatomical Variants** 

/ Vascular

Diagnostic Imaging Techniques

Inflammatory and Infectious Lesions

Malignant Tumours

**Benign Tumours** 

Trauma

**Congenital Lesions** 

Take-Home Messages

References

Test Your Knowledge

33

#### <:>> REFERENCE

#### https://radiopaedia.org/articles/aberrant-right-subclavian-artery

Wasserman JM, Sclafani SJ, Goldstein NA. Intraoperative evaluation of a pulsatile oropharyngeal mass during adenotonsillectomy. Int J Pediatr Otorhinolaryngol. 2006 Feb;70(2):371-5. doi: 10.1016/j. ijporl.2005.07.002. Epub 2005 Aug 19. PMID: 16112205

#### MODERN RADIOLOGY

# / Ectopic Thyroid

Ectopic thyroid tissue (Fig. 32): The thyroid gland normally migrates down from the foramen cecum at the posterior aspect of the tongue to its permanent location in the infrahyoid neck. Ectopic thyroid tissue refers to thyroid tissue found along this embryological course.

#### <:>> REFERENCE

> see also eBook chapter on Pediatric Radiology

#### FIGURE 32

Ectopic thyroid tissue below the hyoid bone (imaging plane indicated with green line) protruding into the preepiglottic space (arrow) as seen on CT. Normal thyroid gland (imaging plane with blue line) in normal anatomic position (asterisks). Images courtesy of Lorenzo Ugga, MD (University of Naples Federico II, Naples, Italy).

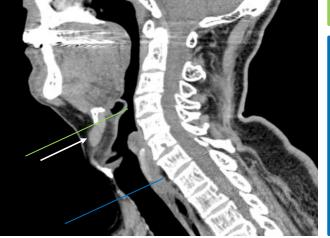

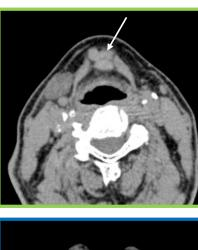

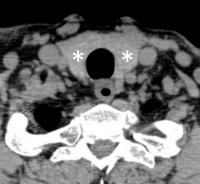



#### CHAPTER OUTLINE:

Anatomy

**Anatomical Variants** 

/ Thyroid

Diagnostic Imaging Techniques

Inflammatory and Infectious Lesions

Malignant Tumours

**Benign Tumours** 

Trauma

**Congenital Lesions** 

Take-Home Messages

References

#### **MODERN**RAD<sup>§</sup>OLOGY

# / Paranasal Sinuses

Onodi cell also known as sphenoethmoidal cell, is a posterior ethmoidal cell. This is pneumatised far laterally and superiorly to the sphenoid cell. Optic nerve and carotid artery often found lateral to the Onodi (instead of sphenoid)

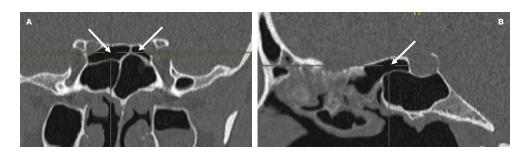

#### FIGURE 33

Bilateral Onodi cells (arrows) as seen on (A) coronal and (B) sagittal CT images.

Nasal septal spurs can be associated with nasal septal deviation. In this case the spur is arising from the left side of the nasal septum and is displacing the middle turbinate superiorly.

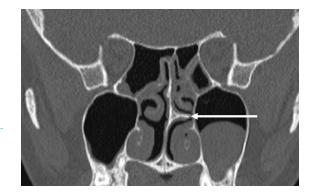

#### FIGURE 34

Nasal septal spur (arrow) as seen on a coronal CT image.



#### CHAPTER OUTLINE:

Anatomy

**Anatomical Variants** 

/ Paranasal Sinuses

Diagnostic Imaging Techniques

Inflammatory and Infectious Lesions

Malignant Tumours

**Benign Tumours** 

Trauma

**Congenital Lesions** 

Take-Home Messages

References

/ Head and Neck Imaging

#### CHAPTER OUTLINE:

Anatomy

**Anatomical Variants** 

Diagnostic Imaging Techniques

Inflammatory and Infectious Lesions

Malignant Tumours

**Benign Tumours** 

Trauma

**Congenital Lesions** 

Take-Home Messages

References

Test Your Knowledge

/ Diagnostic Imaging Techniques

# <=> CORE KNOWLEDGE

# / Conventional X-Ray

Applications of conventional radiography in head and neck imaging:

- Emergency setting retropharyngeal or prevertebral space abscess, suspected acute supraglottitis (Fig. 35)
- Paranasal sinuses/facial bones in the context of trauma

# Dental pathology

- Bony pathology of the maxilla and mandible, e.g., osteonecrosis (**Fig. 36**), cherubism, fibrous dysplasia.
- Conventional sialography (rarely used as mainly replaced by MR sialography)
- Salivary glands to identify calculi (now largely superseded by CT or CBCT)

# > < COMPARE

# ADVANTAGES:

- Is a cheap, simple and quick imaging modality
- + Useful to diagnose calcified sialoliths or Ca2+ within the gland
- + Can identify adjacent osseous lesions
- + Superior spatial resolution

# DISADVANTAGES:

- Radiation penalty
- Cannot identify soft tissue masses
- One-fifth of salivary ductal calculi are radiolucent (Rastogi R et al 2012)

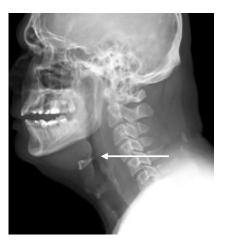

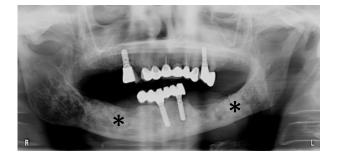

# FIGURE 36

Orthopantomography (OPT) showing an irregular mandibular bony structure with areas of sclerosis and lysis due to osteoradionecrosis (asterisks) in a patient with previous radiotherapy for a head and neck cancer.

# FIGURE 35

# l ateral

conventional X-ray of the neck obtained in the emergency setting showing narrowing of the supraglottic larynx (arrow) due to acute supraglottitis.



# CHAPTER OUTLINE:

Anatomy

**Anatomical Variants** 

# Diagnostic Imaging Techniques

/ Conventional X-Ray

Inflammatory and Infectious Lesions

Malignant Tumours

**Benign Tumours** 

Trauma

**Congenital Lesions** 

Take-Home Messages

# References

# MODERN RADIOLOGY

# Paranasal sinuses/facial bones X-ray:

On plain radiographs the normal sinuses are transradiant because they contain air. Plain films can show mucosal thickening, fluid levels, bone destruction and fractures. High resolution CT is however the preferred imaging modality for the assessment of sinus disease due to its multiplanar capability, high sensitivity and high specificity.

X-ray projections that are normally used include:

Waters view (Fig. 37): best to assess the maxillary and frontal sinuses, the floor of the orbit, orbital rim and infraorbital foramen.

Lateral view (Fig. 38): best for assessment of the sphenoid sinus, sella turcica. The frontal, ethmoid, and maxillary sinuses are superimposed on each other. Other structures that can be visualised include clivus, nasopharynx, hard palate, soft palate and mandible.

Sialography (Fig. 39) uses a digital subtraction method and relies on retrograde intra-ductal injection of a water-soluble, iodinated, contrast medium into Stenson's/Wharton's duct opening.

### FIGURE 39

Conventional sialography showing dilatation of the left Stensen's duct (arrow) associated with globular dilatation of the intraparenchymal ducts (arowheads) consistent with advanced sialectasis.

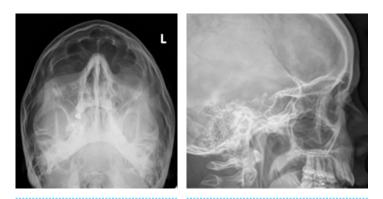

FIGURE 37 Waters view

FIGURE 38 Waters view

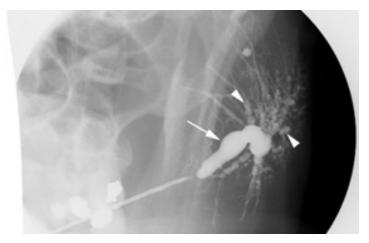



CHAPTER OUTLINE:

Anatomy

Anatomical Variants

Diagnostic Imaging Techniques

/ Conventional X-Ray

Inflammatory and Infectious Lesions

Malignant Tumours

**Benign Tumours** 

Trauma

**Congenital Lesions** 

Take-Home Messages

References

# <=> CORE KNOWLEDGE

# / CT

# Indications

Non-contrast high-resolution CT or CBCT:

- 1. Paranasal sinuses: prior to functional endoscopic sinus surgery (FESS). It provides information about the pathology itself and also highlights important anatomical variants/landmarks which the surgeons needs to know in order to avoid post-operative complications.
- 2. Temporal bones: Inflammatory conditions such as otits media and cholesteatoma. It identifies the pathology and assesses the severity in terms of ossicular erosion/ destruction. In the context of trauma, it detects temporal bone fractures, ossicular dislocations, involvement of the otic capsule.
- 3. Sialolithiasis: Non-contrast CT is highly specific in detecting calcified calculi however it is not indicated in the assessment of salivary gland duct system.
- 4. Any pathology of the bony structures, e.g.,, fibrous dysplasia (Fig. 40), osteoradionecrosis (Fig. 41), fractures, etc.

# >=< FURTHER KNOWLEDGE

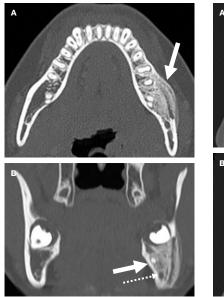

### FIGURE 40

Axial (A) and coronal (B) images from a high-resolution CT demonstrating the presence of fibrous dysplasia involving the left hemimandible (arrow) and clearly delineating its relationship to the inferior alveolar nerve (dashed arrow).

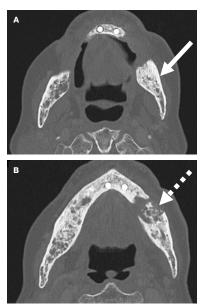

## FIGURE 41

Axial images from a non-contrast high resolution CT demonstrating osteonecrosis of the left mandible (arrow) in (A) with massive bone destruction and sequestrum formation (dashed arrow) in (B) as a complication of radiotherapy for oral cavity SCC.



# CHAPTER OUTLINE:

Anatomy

**Anatomical Variants** 

# Diagnostic Imaging Techniques

/ CT

Inflammatory and Infectious Lesions

Malignant Tumours

**Benign Tumours** 

Trauma

**Congenital Lesions** 

Take-Home Messages

References



# Post-contrast CT scan:

- Acute neck space infections for instance acute epiglottitis, tonsillar abscess, peritonsillar abscess, Ludwig's angina, masticator space abscess after dental extraction, deep neck space infection complicating malignant otitis externa, complicated otomastoiditis, etc.
- 2. Post-trauma: Carotid or vertebral artery dissection, laryngeal trauma.

# > < COMPARE

#### ADVANTAGES:

- Quick and better tolerated by patients. This is particularly useful in trauma and in patients with extensive neck malignances (especially oropharyngeal and laryngeal) who are unable to spend prolonged periods of time in the supine position.
- Multiplanar and volume rendering capability (especially useful to the surgeons when dealing with complex facial/LeFort fractures for surgical planning).
- Demonstrates the osseous lesions/extension and calcification/calculus better than MRI.

- 3. Staging of head and neck malignancies particularly when MRI is contraindicated.
- Osteonecrosis of the mandible or maxilla: following radiotherapy or bisphosphonate therapy. To rule out associated abscesses or disease recurrence in the context of known malignancy.

# DISADVANTAGES:

- Uses ionising radiation with its inherent risks.
- Limited soft tissue contrast resolution when compared to MRI limiting its value for locoregional staging of certain head and neck malignancies such as nasopharyngeal, oral cavity and oropharyngeal cancer.
- Certain artefacts from dental restoration may obliterate the region of interest, significantly limiting its diagnostic accuracy.

# MODERN RAD<sup>\$</sup>OLOGY



# CHAPTER OUTLINE:

Anatomy

**Anatomical Variants** 

# Diagnostic Imaging Techniques

/ CT

Inflammatory and Infectious Lesions

Malignant Tumours

Benign Tumours

Trauma

**Congenital Lesions** 

Take-Home Messages

# References

#### CORE KNOWLEDGE <=>

# MODERN RAD<sup>§</sup>OLOGY

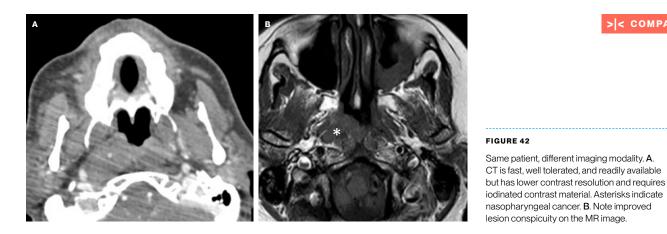

# > < COMPARE



# CHAPTER OUTLINE:

# Anatomy

Anatomical Variants

# **Diagnostic Imaging** Techniques

/ CT

Inflammatory and Infectious Lesions

Malignant Tumours

**Benign Tumours** 

Trauma

Congenital Lesions

Take-Home Messages

References

Test Your Knowledge

# **FIGURE 43**

Patient with a left-sided oral tongue cancer, which was obscured by the artefacts arising from dental fillings on CT in A. (arrows) but was then picked up on MRI (asterisk) in B. MRI is less affected by dental fillings than CT.

# <!> ATTENTION

MRI has a higher contrast resolution than CT (Fig. 42).

MRI is less affected by dental artifacts than CT (Fig. 43).

nasopharyngeal cancer. B. Note improved

# 42

# MODERN RADIOLOGY

# / Imaging

Head and Neck

Anatomy

Anatomical Variants

Diagnostic Imaging Techniques

/ CBCT

Inflammatory and Infectious Lesions

Malignant Tumours

**Benign Tumours** 

Trauma

**Congenital Lesions** 

Take-Home Messages

References

Test Your Knowledge

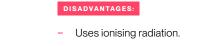

- Unable to assess the soft tissues, only bones.



## ADVANTAGES:

- + Quick and well-tolerated by patients.
- + Higher spatial resolution compared to conventional multidetector CT.
- + Lower radiation dose compared to conventional CT.
- + Multiplanar and volume rendering capability.

# <=> CORE KNOWLEDGE

# / CBCT

# Indications

(Some are identifical to those of high-resolution non-contrast CT)

Paranasal sinuses: prior to functional endoscopic sinus surgery. It provides information about the pathology itself and also highlights important anatomical variants/landmarks which the surgery needs to know in order to avoid post-operative complications. Temporal bones: Inflammatory conditions such as otomastoiditis, otits media and cholesteatoma. It identifies the pathology and assesses the severity in terms of ossicular erosion/destruction. **Dental imaging:** Extensively used prior to dental implantation or dental extraction to help localise the inferior alveolar nerve. Also helps for volume measurement of odontogenic lesions pre- and post-operatively.

# MODERN RAD<sup>\$</sup>OLOGY

# / MRI

# Indications

# Pre- and post-contrast MRI:

1. Locoregional staging of head and neck

malignancy: Certain parts of the head and neck are much better delineated with MRI such as the nasopharynx, oropharynx and oral cavity. MRI has the capability of demonstrated the presence of local invasion of the nerves (perineural spread) which is critical for staging. Intracranial extension is also clearly depicted on MRI.

- 2. Pediatric head and neck emergencies: For instance, subperiosteal abscesses complicating acute sinusitis to delineate any intraorbital extension, cavernous sinus thrombosis or subdural abscess formation.
- 3. Detection of tumour recurrence after treatment: MRI is superior to CECT.

# Non-contrast MRI

- 1. Cholesteatoma imaging: essential in detecting chlesteatoma recurrence after surgery.
- 2. MR Sialography: used to study the ductal system precluding the need for direct contrast injection into the duct.

# > < COMPARE

# ADVANTAGES:

- + No ionising radiation.
- + Multiplanar and volume rendering capability (especially useful to the surgeons for surgical planning.
- Superior soft tissue contrast resolution allowing better characterisation of the lesion based on its signal characteristics and enhancement pattern.
- Certain artefacts from dental restoration may obliterate the region of interest limiting the diagnostic MRI accuracy, however, in most cases MRI allows superior lesion delineation in comparison to CT (Fig. 43 from page 38).
   MR sialography can be performed in patients with acute sialadenitis, which is a contraindication to X-ray

sialography (page 35).

# DISADVANTAGES:

- Standard contraindications to MRI (claustrophobia, certain types of pace-makers, neurostimulators, ferromagnetic foreign bodies).
- Longer exam when compared to US and CT.
- More susceptible to motion artefacts (swallowing, breathing and pulsation artefacts).
- Patients with extensive neck malignances (especially oropharyngeal and laryngeal) or tracheostomies are unable to spend prolonged periods of time in the supine position.



# CHAPTER OUTLINE:

Anatomy

**Anatomical Variants** 

# Diagnostic Imaging Techniques

/ MRI

Inflammatory and Infectious Lesions

Malignant Tumours

**Benign Tumours** 

Trauma

**Congenital Lesions** 

Take-Home Messages

References

# MODERN RAD<sup>\$</sup>OLOGY

# / Ultrasound

# Indications

- Assesment and classification of thyroid lesions.
- Suspected salivary gland tumours.
- Sialolithiasis.
- Acute sialadenitis.

# > < COMPARE

### ADVANTAGES:

- Quick and cheap.
- Noninvasive.
- + No ionising radiation.
- + Helps in diagnosing sialolithiasis.
- + Differentiates cystic from solid lesions.
- + Aids in guiding the exact site of FNA or biopsy in suspected salivary gland lesions or lymph node metastases.
- In experienced hands, it helps differentiate intra-parotid nodes from true intraparenchymal lesions.
- + Excellent spatial resolution.

- Helps distinguish solid from cystic lesions in the neck.
- High specificity and sensitivity for pathological lymph nodes (Figs. 44, 45). Can distinguish between benign and malignant lymph nodes based on their shape, size and pattern of vascularit.

**DISADVANTAGES:** 

-

-

\_

\_

Operator dependent.

imaging documentation.

Cannot evaluate the deep

lobe of the parotid gland.

No standardized, reproducible

Unable to assess retrosternal.

retropharyngeal, skull base or

any other deep-seated lesions.

# FIGURE 44

Targeted US image demonstrating a morphologically abnormal lymph node which has cystic portions (asterisks) and

has no central fatty hilum. FNA was performed and confirmed the presence of metastatic non-keratinizing SCC from a nasopharyngeal primary.

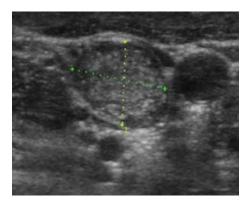

### FIGURE 45

US shows a pathological lymph node. It is round, with no fatty hilum and contains several microcalcifications (small hyperechoic areas). Findings are pathognomonic of metastatic papillary carcinoma.



# CHAPTER OUTLINE:

Anatomy

**Anatomical Variants** 

# Diagnostic Imaging Techniques

/ Ultrasound

Inflammatory and Infectious Lesions

Malignant Tumours

**Benign Tumours** 

Trauma

**Congenital Lesions** 

Take-Home Messages

References

# Indications

- Staging of malignancies affecting the head and neck, e.g., head and neck squamous cell carcinoma, lymphoma (**Fig. 46**), melanoma, some forms of thyroid cancer.
- Baseline imaging before commencement of treatment.
- Assessing response to therapy.
- Evaluation of disease recurrence.
- As a problem-solving tool in cases of tumour of unknown origin.
- Suspected malignant transformation in plexiform neurofibromata (NF type 1).

# >< COMPARE

# ADVANTAGES

- Enables acquisition of both functional and anatomical information in a single study
- + May have diagnostic value detecting metastatic lesions which might be missed with conventional imaging
- + Can assess locoregional lymph node spread more precisely than CT

# DISADVANTAGES:

- Ionising radiation
- Long acquisition times
- Limited spatial resolution

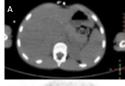



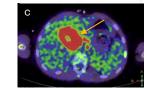

## FIGURE 46

Extensive nodal, skeletal, liver, and testicular metastatic disease with possible lung involvement in a pediatric patient with non-Hodgkin's lymphoma of the mandible and maxilla. a. Axial CT image through the liver. b Corresponding PET image showing a large hypermetabolic lesion (arrow). c. PET CT fused image. Arrow points at liver metastasis. d. 3D PET whole body projection showing multiple FDG avid lesions.

# <...> REFERENCE

Lecchi M, Fossati P, Elisei F, Orecchia R, Lucignani G. Current concepts on imaging in radiotherapy. Eur J Nucl Med Mol Imaging. 2008 Apr;35(4):821-37. doi: 10.1007/s00259-007-0631-y. Epub 2007 Oct 31. PMID: 17972074. Clinical indications for positron emission tomography. Oxford University Hospitals. 2003. National Health Service. UK

D



# CHAPTER OUTLINE:

Anatomy

**Anatomical Variants** 

# Diagnostic Imaging Techniques

/ PET CT

Inflammatory and Infectious Lesions

Malignant Tumours

**Benign Tumours** 

Trauma

**Congenital Lesions** 

Take-Home Messages

References





### CHAPTER OUTLINE:

Anatomy

Anatomical Variants

Diagnostic Imaging Techniques

Inflammatory and Infectious Lesions

Malignant Tumours

**Benign Tumours** 

Trauma

**Congenital Lesions** 

Take-Home Messages

References

Test Your Knowledge

/ Inflammatory and Infectious lesions

# MODERN RADIOLOGY

# / Sinusitis & Complications

In inflammatory conditions of the paranasal sinuses, the imaging modality employed depends on the clinical situation.

As plain radiography is non-sensitive and non-specific, it has been largely replaced by CT (higher definition, superior detail and multiplanar capability).

# General rules:

Chronic sinusitis and nasal polyposis: Non-contrast multidetector low dose CT or cone beam CT (CBCT)

Prior to FESS (functional endoscopic sinus surgery): Non-contrast low dose CT/CBCT (Fig. 47)

Evaluation of congenital anomalies (cherubism, fibrous dysplasia) Non-contrast CT/CBCT

Acute sinusitis with suspected orbital or intracranial complications: Contrast enhanced CT (emergency situation). If CT diagnosis is not clear, further evaluation with MRI is required to rule out intraorbital extension, subdural/ epidural abscess formation and cavernous sinus thrombosis.

# Should CT or CBCT be used?

- CT: Can be used with or without iv. contrast. Allows assessment of soft tissues especially in the emergency setting
- CBCT: Useful pre-FESS to highlight important anatomical landmarks and variants. Allows assessment of dental pathology. Not suitable for assessment of the soft tissues

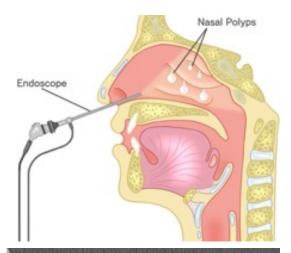

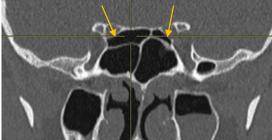

### **FIGURE 47**

Coronal reconstructed image from a high-resolution CT. Bilateral Onodi cells (arrows). This puts the optic nerves at risk of damage during FESS and can only be identified at pre-operative imaging with CT or CBCT.



# CHAPTER OUTLINE:

Anatomy

Anatomical Variants

Diagnostic Imaging Techniques

# Inflammatory and Infectious Lesions

/ Sinusitis & Complications

Malignant Tumours

Benign Tumours

Trauma

**Congenital Lesions** 

Take-Home Messages

References

#### CORE KNOWLEDGE <=>

In the emergency setting, if there is suspicion of acute sinusitis with potential intraorbital or intracranial complications (Figs. 48 and 49), one must first start by requesting a contrast enhanced CT of the brain and sinuses.

CT with contrast allows precise abscess localisation and volume measurements, which aid surgical decision making.

MRI is used to search for cavernous sinus thrombosis or any other intracranial complications especially in cases with unclear CT features. In addition, MRI is superior to CT for distinguishing between cellulitis and abscess, a distinction which has therapeutic implications.

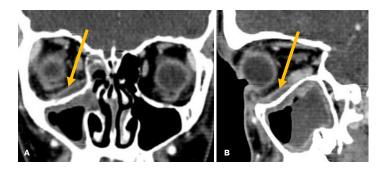

#### **FIGURE 48**

8-year-old boy presenting with severe left orbital cellulitis associated with diplopia. Contrast enhanced CT reconstructed in the coronal (a) and sagittal planes (b) confirms the presence of a subperiosteal abscess in the floor of the right orbit (vellow arrow). This was a complication of ipsilateral ethmoid and maxillary sinusitis.

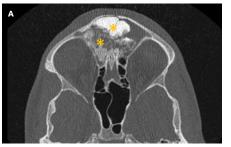

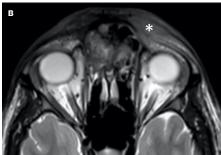

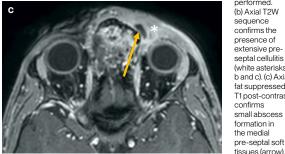



# CHAPTER OUTLINE:

Anatomy

**FIGURE 49** 

18-year-

cellulitis secondary to a

old patient

presenting

with pre-septal

large sinonasal osteoma (yellow

asterisks) in (a), showing a

characteristic

"Aunt Minnie" appearance on CT (a) with

"popcorn" calcifications.

performed.

(b) Axial T2W sequence

confirms the presence of

extensive preseptal cellulitis (white asterisks in

b and c). (c) Axial fat suppressed T1 post-contrast

confirms

small abscess

pre-septal soft

formation in

the medial

Further evaluation with MRI was Anatomical Variants

**Diagnostic Imaging** Techniques

# Inflammatory and Infectious Lesions

/ Sinusitis & Complications

Malignant Tumours

**Benign Tumours** 

Trauma

**Congenital Lesions** 

Take-Home Messages

References

Test Your Knowledge

48

# MODERN RADIOLOGY

# MODERN RAD<sup>\$</sup>OLOGY

# Acute Invasive Fungal Rhinosinusitis

In an immunocompromised patient (elderly diabetic or receiving chemotherapy), acute sinusitis is a medical emergency. Mucormycosis may rapidly progress to dry gangrene (Fig. 50).

Contrast enhanced CT (CECT) with soft tissue & bone windows allows to evaluate soft tissue infiltration & bone erosion in the emergency situation.

However, MRI is superior for evaluating intraorbital & intracranial extension of mucormycosis, defining the extent of affected areas. Affected areas present as nonenhancing lesions at MRI.



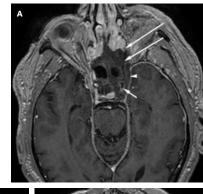

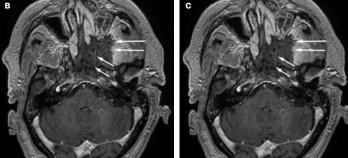

#### **FIGURE 50**

64 y/o male with h/o acute leukemia presents with severe frontal headache and facial paresthesia posttooth extraction. Acute invasive fungal rhinosinusitis: rapidly progressive (hours to days) transmucosal fungal sinus infection with vascular, bone, soft tissue, orbit, & intracranial invasion → "dry gangrene". Axial post-contrast T1W images demonstrate (a) absent mucosal enhancement of the sphenoid sinuses and superior turbinates (long arrows), left cavernous sinus thrombosis (arrowhead), thrombus in the left internal carotid artery (short arrow). (b) Dry gangrene in the superior turbinate, sphenoid sinus and cavernous sinus on the left (arrows), and (c) has spread to the nasal septum and left masticator space. The lack of enhancement over the nasal turbinate has been named the "black turbinate sign".



### CHAPTER OUTLINE:

Anatomy

**Anatomical Variants** 

Diagnostic Imaging Techniques

# Inflammatory and Infectious Lesions

 / Sinusitis & Complications

Malignant Tumours

Benign Tumours

Trauma

**Congenital Lesions** 

Take-Home Messages

References

Test Your Knowledge

49

# <!> ATTENTION

Admission and urgent MRI **is a must**. CT may only show the tip of the iceberg!

# **MODERN**RAD<sup>§</sup>OLOGY

# / Tonsillitis and Peritonsillar Abscess

# / Tonsillitis

**Tonsillitis:** refers to inflammation of any of the tonsils and is the most common head and neck infection in adolescents and young adults. Patients present with dysphagia, fever, tender cervical lymph nodes, ear pain and occasionally trismus (depending on the severity). Usually caused by group A beta-hemolytic streptococci but may be viral in origin (adenovirus, CMV or herpes).

Imaging is **not** indicated in uncomplicated cases and is a clinical diagnosis.

If left untreated this may spread to the peritonsillar space and form a peritonsillar abscess (see next page). Infection can spread to the adjacent neck spaces including (amongst others) the supraglottis (Fig. 51). Epiglottitis may sometimes ensue. It is a life-threatening condition especially in children due to the risk of airway compromise. Diagnosis is clinical. CT is only obtained when diagnosis is uncertain however extreme caution should be exercised as placing a child in the supine position can precipitate respiratory arrest.

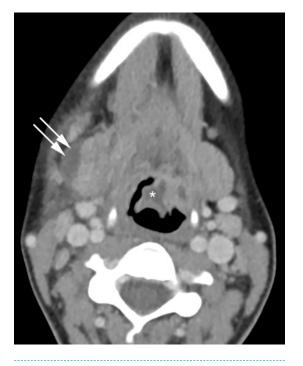

#### **FIGURE 51**

Axial contrast enhanced CT in a 31-year-old female patient presenting with painful facial and submandibular swelling. CRP 400. There is oedema of the epiglottis (asterix) and fluid in the submandibular space (double arrows)



## CHAPTER OUTLINE:

Anatomy

**Anatomical Variants** 

Diagnostic Imaging Techniques

# Inflammatory and Infectious Lesions

/ Tonsillitis and Peritonsillar Abscess

Malignant Tumours

**Benign Tumours** 

Trauma

**Congenital Lesions** 

Take-Home Messages

References

Test Your Knowledge

50

# MODERN RAD<sup>\$</sup>OLOGY

# / Peritonsillar Abscess

Peritonsillar abscess (also known as quinsy) is the most common deep neck space infection complicating acute or recurrent tonsillitis. Usually caused by beta-hemolytic streptococci. Unilateral odynophagia, altered voice quality, trismus and excessive drooling are highly indicative of a peritonsillar abscess.

# Imaging Modalities:

CT scan of the neck after contrast administration (CECT) is 75% specific and 100% sensitive for this diagnosis (**Fig. 52**). It is also useful to exclude the presence of other associated complications such as septic thrombophlebitis of the internal jugular vein (Lemierre syndrome).

- / US is unable to delineate the true extent of the infection.
- Treatment is always by surgical aspiration or incision and drainage. Conversely tonsillitis is managed with antibiotics.
- An important differential diagnosis is an intratonsillar (also known as tonsillar) abscess.

**Tonsillar abscess** is an uncommon complication of tonsillitis occurring in both children and adults presenting with sore throat and fever for several days. CECT is indicated depending on the clinical situation. It easily demonstrates an abscess within the palatine tonsil. Medical management is usually undertaken in the acute setting. This may be followed by an elective tonsillectomy at a later stage.

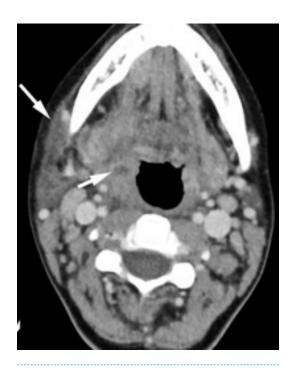

#### **FIGURE 52**

Axial contrast enhanced CT in a 31-year-old female patient presenting with painful facial and submandibular swelling. CRP 400. There is oedema of the epiglottis (asterix) and fluid in the submandibular space (double arrows).



### CHAPTER OUTLINE:

Anatomy

Anatomical Variants

Diagnostic Imaging Techniques

# Inflammatory and Infectious Lesions

/ Tonsillitis and Peritonsillar Abscess

Malignant Tumours

**Benign Tumours** 

Trauma

**Congenital Lesions** 

**Take-Home Messages** 

References

Test Your Knowledge

# <:>> REFERENCE

Capps EF, Kinsella JJ, Gupta M, Bhatki AM, Opatowsky MJ. Emergency imaging assessment of acute, nontraumatic conditions of the head and neck. Radiographics. 2010 Sep;30(5):1335-52. doi: 10.1148/rg.305105040. Erratum in: Radiographics. 2011 Jan-Feb;31(1):316. PMID: 20833854.

# / Sialolithiasis and Sialadenitis including Autoimmune Conditions

# / Sialolithiasis

Sialolithiasis Is the most common disease of the salivary glands. 80-90% of stones occur in the submandibular gland with the remaining 10-20% affecting the parotid gland. Uric acid stones may form in gout - the only systemic disease known to produce salivary stones.

# Imaging Modalities:

- Plain film with up to 80% of submandibular and 60% of parotid stones visible on this modality.
- Non-contrast CT or CBCT is highly sensitive for small stones not otherwise visible on plain films. Non-calcified stones and duct dilatation are best observed with sialographic studies.
- US is able to visualise the stone (Fig. 53) and the gland itself. It can also identify radiolucent stones. Small stones (<2mm) may however be missed on US. US can also confirm the presence of acute sialadenitis if present.
- Conventional sialography: Main indication is chronic parotid or submandibular sialadenitis. Acute sialadenitis is a contraindication. Irregular pooling of contrast and ductal obstruction without calculi are indirect signs of malignancy.

Disadvantages include radiation exposure, non-visualisation of gland parenchyma, allergic reactions to iodinated contrast material (> see eBook chapter on Contrast Agents).

MR sialography (MRS): no contrast injection is necessary for ductal assessment as MRS uses fluid-sensitive sequences with saliva appearing as hyperintense on heavily T2W sequences (Fig. 54). Acute sialadenitis is not a contraindication to MRS. MRS can also diagnose incidental gland pathology.

# <!> ATTENTION

Although MRS has a poorer spatial resolution compared to conventional sialography, it has a similar diagnostic performance as conventional sialography for calculi, ductal stenoses and autoimmune pathology (Sjögren's). In many institutions, it has entirely replaced conventional sialography.

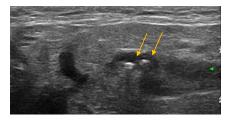

# FIGURE 53

Targeted US scan of the submandibular gland in a lady with swelling and pain of the right submandibular region after eating. US shows stones (arrows) impacted within a dilated duct.

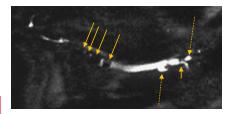

# FIGURE 54

MR sialography (sagittal view) of the right submandibular gland showing multiple calculi (arrows) in Wharton's duct. Note dilatation of the duct, formation of small sialoceles (dashed arrows) and strictures (short arrow) typical of chronic sialadenitis. Saliva is strongly hyperintense while calculi appear as hypointense filling defects.



# CHAPTER OUTLINE:

Anatomy

Anatomical Variants

Diagnostic Imaging Techniques

# Inflammatory and Infectious Lesions

- Sialolithiasis and Sialadenitis including Autoimmune Conditions
- Malignant Tumours

**Benign Tumours** 

Trauma

**Congenital Lesions** 

Take-Home Messages

References

# / Sialadenitis

**Sialadenitis** is inflammation of the salivary glands. It can be acute or chronic.

Acute sialadenitis is a clinical diagnosis which can be treated medically. The role of imaging is to exclude complications such as intraglandular abscess or to exclude obstructing calculi.

Chronic sialadenitis needs further evaluation by imaging to determine the cause and assess the ductal system. Sialectasis is dilatation of the ducts which is due to a variety of causes including infective and autoimmune (such as Sjögren's syndrome, Fig. 55)

# Imaging Modalities:

- US can assess the size and architecture of gland parenchyma. In Sjögren's syndrome the gland is coarse and heterogenous with multiple dilated peripheral ducts.
- Conventional sialography: depicts the presence of sialectasis and helps determine its severity. Disadvantages include radiation dose, allergic reactions to iodinated contrast material, and that sometimes the radiologist might not be able to cannulate or opacify the ducts due to severe stenoses.
- 3. MR sialography: Is highly sensitive for the detection of sialectasis even during very early stages. It can identify concurrent/incidental pathology within the gland. MR sialography can be combined with routine contrast-enhanced MRI sequences for improved lesion assessment.



There is no role for CT in this clinical scenario.

# 100

# FIGURE 55

Gentleman in his 30's, poorly controlled diabetic, presenting with recurrent episodes of sialadenitis. Axial image from a volume rendered MR sialography showing multiple dilated peripheral ducts presenting as "microcysts" typical of Sjögren's syndrome.



### CHAPTER OUTLINE:

MODERN RADIOLOGY

Anatomy

**Anatomical Variants** 

Diagnostic Imaging Techniques

# Inflammatory and Infectious Lesions

Sialolithiasis and Sialadenitis including Autoimmune Conditions

Malignant Tumours

**Benign Tumours** 

Trauma

**Congenital Lesions** 

Take-Home Messages

References

Test Your Knowledge

53

# / Lymphadenitis

# / Tuberculous (TB) Cervical Lymphadenitis

Tuberculous (TB) cervical lymphadnitis (sometimes referred to as scrofula) is the commonest manifestation of extrapulmonary TB in endemic areas, as well as in the immunocompromised population and intravenous drug abusers.

In contrast to suppurative bacterial lymphadenitis, these lymph nodes are not tender have less inflammatory changes in the overlying skin. If left untreated, they may discharge spontaneously.

# Imaging modalities

Contrast enhanced CT. If TB is suspected a CT of the neck and chest should be obtained in order to look for evidence of pulmonary disease.

Appearance of this disease entity is quite characteristic on CT and MRI (Fig. 56) and manifests as a conglomerate of neck nodes with central necrosis and thick, peripheral enhancement along with regional inflammatory changes.

# <!> ATTENTION

TB lymph nodes should not be confused with necrotic metastatic lymphadenopathy from squamous cell carcinoma which may look similar (Fig. 57.). The clinical history is extremely important including history of smoking, alcohol abuse and ethnicity (is the patient coming from a country where TB is endemic?).

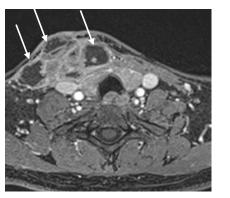

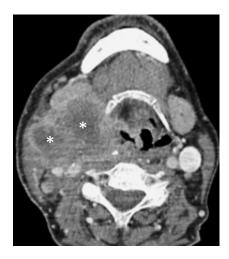

# FIGURE 56

Axial contrast enhanced fatsuppressed T1W sequence obtained in a 37-year-old lady who presents with a right sided neck lump. There is a multiloculated mass in the right lower neck (arrows) extending anterior the thyroid gland, demonstrating solid and cystic components and reaching the skin. This was biopsy proven tuberculous lymphadenitis.



# CHAPTER OUTLINE:

Anatomy

Anatomical Variants

Diagnostic Imaging Techniques

# Inflammatory and Infectious Lesions

/ Lymphadenitis

**Malignant Tumours** 

**Benign Tumours** 

53 v/o man presenting with a 2-month history of neck swelling. progressive dysphagia, weight loss and hemoptysis. Contrast enhanced CT scan of the neck at the level of the epiglottis demonstrating extensive metastatic right cervical lymphadenopathy (asterisks).

**FIGURE 57** 



**Congenital Lesions** 

Take-Home Messages

References

Trauma

Test Your Knowledge

54

# / Suppurative Lymphadenitis and Reactive Lymph Nodes

**Suppurative lymphadenitis** is inflammation of the lymph nodes which undergo liquefactive necrosis if left untreated, which may require drainage. This is more common in children although it can occur in elderly diabetics or immunocompromised patients. Bacterial infection is the commonest cause of suppurative cervical adenitis (due to Staph aureus and group A Streptococcus).

# Imaging Modalities:

**Ultrasound:** to identify the presence of abscess formation and guide drainage. If deep neck space involvement is suspected, then contrast enhanced CT is warranted. This will help determine the epicenter of the lesion and its extent prior to aspiration or surgical drainage.

**Reactive lymph nodes:** the most common cause in children includes viral illnesses of the upper respiratory tract; in young adults one should consider EBV (infectious mononucleosis). The lymph nodes maintain an oval shape albeit enlarged. They may exceed 2cm in size.

**Ultrasound** to assess the internal architecture. It can be difficult to distinguish reactive lymph nodes from low-grade lymphoma and when in doubt US guided core biopsy is indicated. If there is suspicion of malignancy, contrast enhanced CT or MRI should be performed.

If the lymph nodes are supraclavicular or in the posterior triangle of the neck, they should raise the suspicion of malignancy.

# MODERN RADIOLOGY



# CHAPTER OUTLINE:

Anatomy

Anatomical Variants

Diagnostic Imaging Techniques

# Inflammatory and Infectious Lesions

/ Lymphadenitis

Malignant Tumours

**Benign Tumours** 

Trauma

**Congenital Lesions** 

Take-Home Messages

References

# / Otomastoiditis and Complications

**Otomastoiditis** can be acute or chronic and refers to inflammation of the middle ear and mastoid air cells. The chronic type is due to Eustachian tube dysfunction. The diagnosis of acute mastoiditis remains clinical.

The **acute** type is usually due to bacterial infection and is the commonest complication of acute otitis media (**Fig. 58**). Incipient otomastoiditis can progress to acute coalescent mastoiditis which can be complicated by the following:

- Subperiosteal abscess
- / Subdural empyema

- Bezold abscess
- Labyrinthitis

/ Cerebral abscess/ Dural venous sinus thrombosis

/ Epidural abscess

# Imaging modalities

Contrast enhanced CTallows assessment of erosion of the bony structures (including of the mastoid air cell bony septae – coalescent mastoiditis, and of the lateral wall of the mastoid process) and identification of subperiosteal and Bezold abscesses, as well as intracranial abcesses (epidural, subdural or intracerebral).

> see eBook chapter on Central Nervous System

# <!> ATTENTION

Contrast enhanced MRI of the temporal bone is more sensitive for assessing intracranial complications and to identify the presence of labyrinthitis.

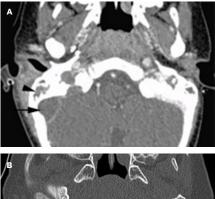

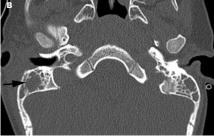

## FIGURE 58

Post-contrast CT shows (a) right coalescent mastoiditis (black arrowhead) and ipsilateral sigmoid sinus thrombosis (black arrow) – both complications of otomastoiditis. CT with bone window settings (b) better depicts the right coalescent mastoiditis (black arrow). Note contralateral mastoid effusion.



# CHAPTER OUTLINE:

Anatomy

Anatomical Variants

Diagnostic Imaging Techniques

# Inflammatory and Infectious Lesions

Otomastoiditis and Complications

Malignant Tumours

**Benign Tumours** 

Trauma

**Congenital Lesions** 

Take-Home Messages

References

Head and Neck Imaging

# CHAPTER OUTLINE:

Anatomy

Anatomical Variants

Diagnostic Imaging Techniques

Inflammatory and Infectious Lesions

Malignant Tumours

**Benign Tumours** 

Trauma

**Congenital Lesions** 

Take-Home Messages

References

Test Your Knowledge

# / Malignant Tumours

# / Squamous Cell Carcinoma

# / Nasopharynx

Squamous cell carcinoma (SCC) is the most common malignant primary in the head and neck and is classified and staged according to its location (nasopharynx, oropharynx, larynx, oral cavity and sinonasal) and following the **TNM manual** of the UICC (Union Internationale contre le Cancer).

# Nasopharyngeal carcinoma:

# <!> ATTENTION

- Best imaging modality for this region is MRI (Fig. 59). One of the reasons is that this type of cancer is staged according to the degree of locoregional spread and many of the soft tissues are better delineated with MRI particularly in the presence of skull base invasion and intracranial extension.
- MRI also allows staging of cervical lymph node involvement.
- PETCT is employed to identify the presence of distant metastatic spread. Nasopharyngeal carcinoma can metastasise to the liver, lungs and bones.

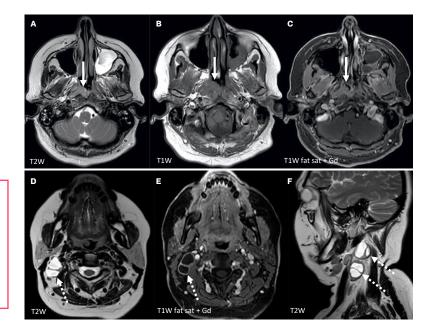

## FIGURE 59

Axial MRI showing a small SCC of the right nasopharynx (white arrows), exhibiting intermediate signal on the T2W sequence (a), low signal on T1W (b), and homogenous enhancement on the fat suppressed T1W sequence (c). Ipsilateral necrotic lymph nodes (dashed arrows) are seen on the axial T2W (d), and fat suppressed T1W (e) and on the sagittal T2 sequence (f). Patient (40-year-old lady) presented with a painless right sided neck lump.



# CHAPTER OUTLINE:

Anatomy

Anatomical Variants

Diagnostic Imaging Techniques

Inflammatory and Infectious Lesions

# **Malignant Tumours**

/ Squamous Cell Carcinoma

**Benign Tumours** 

Trauma

**Congenital Lesions** 

Take-Home Messages

References

# / Oral Cavity

# <!> ATTENTION

Oral cavity squamous cell carcinoma (SCC) (Figs. 60-63):

- Best imaging modality for this region is MRI. MRI is also be able to pick up lesions which would otherwise be obscured by dental streak artefacts if imaged with CT (see page 38)
- MRI also allows also staging of cervical lymph nodes
- In cases of advanced disease, PETCT may also be employed to identify the presence of distant metastatic spread

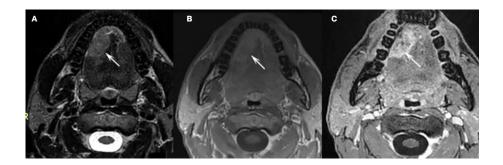

# FIGURE 60

Axial MRI of an oral cavity SCC shows a solid mass involving the left lateral border of the tongue showing intermediate signal intensity on T2 sequence (a), and homogenous enhancement on the non-fat suppressed T1 (b) and fat suppressed T1 (c) indicated by the white arrow in each case.

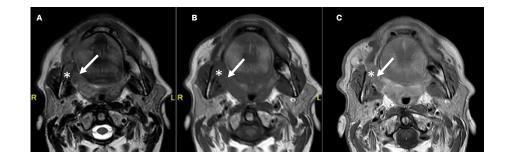

# FIGURE 61

Axial MRI of a right retromolar trigone lesion – here MRI is crucial for accurate locoregional staging. (a) T2W (b) pre-contrast T1 and (c) post-contrast T1, each show an infiltrative mass originating in the retromolar trigone (white arrow) and invading the adjacent angle of the mandible (asterisk).



# CHAPTER OUTLINE:

Anatomy

Anatomical Variants

Diagnostic Imaging Techniques

Inflammatory and Infectious Lesions

# **Malignant Tumours**

/ Squamous Cell Carcinoma

Benign Tumours

Trauma

**Congenital Lesions** 

Take-Home Messages

References

# >=< FURTHER KNOWLEDGE

# **MODERN**RAD<sup>§</sup>OLOGY

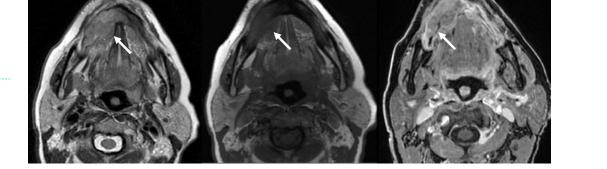

intermediate signal on T2, with profoundly low signal in the affected marrow on T1 (b, arrow). (c) The lesion enhances homogenously on the fat suppressed T1 sequence (arrow). This case delineates how MRI can clearly show marrow invasion precluding the need for CT particularly in advanced cases. Conversely integration with CT would be useful in instances where the presence of cortical erosion is equivocal.

В

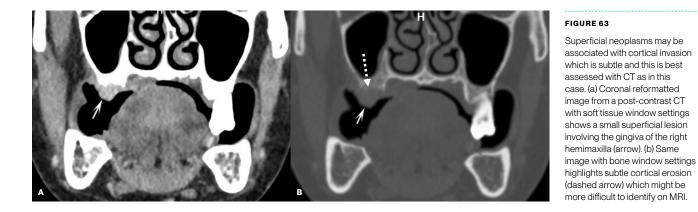

# Head and Neck Imaging

# CHAPTER OUTLINE:

Anatomy

Anatomical Variants

Diagnostic Imaging Techniques

Inflammatory and Infectious Lesions

# **Malignant Tumours**

/ Squamous Cell Carcinoma

**Benign Tumours** 

Trauma

**Congenital Lesions** 

Take-Home Messages

References

Test Your Knowledge

# 60

# FIGURE 62

Axial MRI in a 69y/o patient shows an extensive lesion in the right mandibular alveolar mucosa with bone invasion and involving the floor of mouth and buccal mucosa. (a) It has an

Squamous cell carcinoma (SCC) is by far the most common (98%) primary tumour of the larynx.

It occurs in men over 50 and is associated with smoking and alcohol abuse.

Classification is based on the subsite involved: supraglottic (20–30%), glottic (50–60%), subglottic (5%), and transglottic (spanning two or more subsites). The subsite will determine the clinical presentation, as well as management.

Glottic carinomas (**Fig. 64**) often present earlier with dysphonia. They rarely metastasise due to the poor lymphatic drainage of the glottis.

Supraglottic carcinomas (Fig. 65) are often asymptomatic, thus usually present later purporting a much poorer prognosis. Symptoms are due to lymphadenopathy or trans-spatial spread, such as tender neck mass, sore throat, dysphagia/odynophagia, or referred ear pain.

Subglottic carcinomas typically present with dyspnea and/or stridor.

# <!> ATTENTION

Imaging modalities: best choice contrastenhanced CT (CECT) or MRI. CT has less motion artefacts. CT needs to be obtained with thin slices and dedicated reformats. MRI is superior to CT to assess cartilaginous and extra-laryngeal invasion; however, MRI may be problematic if the patient is non-compliant because of dvspnea.

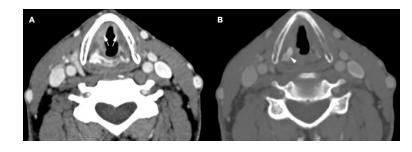

#### **FIGURE 64**

61y/o M presenting with irregular ulcerated lesions along both true vocal cords at endoscopy. (a) Axial contrast enhanced CT image (soft tissue window settings) shows a lesion centered on the glottis bilaterally larger on the right (arrows). (b) Same image in bone window settings shows sclerosis of the right arytenoid cartilage (arrowhead), which can indicate cartilage invasion.

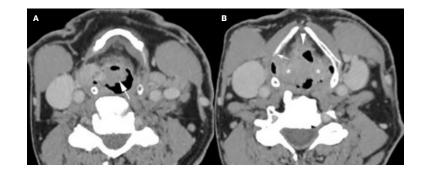

### **FIGURE 65**

64 y/o M, with right sided throat pain and hoarseness. A supraglottic tumour was seen endoscopically. Contrast enhanced CT shows a lesion partly exophytic (arrow in a), involving both aryepiglottic folds (asterisks in b), invading the pre-epiglottic fat (arrowhead) and coming into contact with the inner margin of the right thyroid cartilage (arrow in b).



### CHAPTER OUTLINE:

Anatomy

Anatomical Variants

Diagnostic Imaging Techniques

Inflammatory and Infectious Lesions

# **Malignant Tumours**

/ Squamous Cell Carcinoma

Benign Tumours

Trauma

**Congenital Lesions** 

Take-Home Messages

References

# / Sinonasal Tumours

For the evaluation of sinonasal tumours, CT and MRI are complementary. Both imaging modalities must be obtained as MRI allows distinction between tumour and associated peri-tumoral inflammation while CT allows improved assessment of subtle bone erosion/destruction.

**Fig. 66 and 67 illustrate** a histologically proven carcinosarcoma. This is a highly malignant tumour.

This case highlights the importance of multimodality imaging (CT and MRI, particularly the latter) for better tissue characterisation and anatomical delineation. There is much overlap between different malignant entities and histological correlation is crucial.

Important findings to look for include:

- Bone destruction
- Intracranial invasion
- Intraorbital invasion
- / Perineural spread

# <:>> REFERENCE

Hasnaoui J, Anajar S, Tatari M, et al. Carcinosarcoma of the maxillary sinus: A rare case report. Ann Med Surg (Lond). 2017).

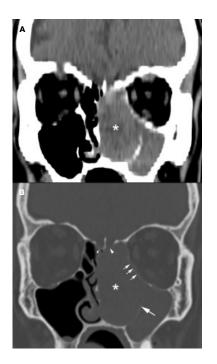

### FIGURE 66

Coronal reformatted images from a noncontrast CT in soft tissue window (a) and bone window settings (b). The mass (asterisk) causes resorption of the cribriform plate (arrowhead) and lamina papyracea (short arrows) and lateral bowing of the medial wall of the left maxillary sinus.

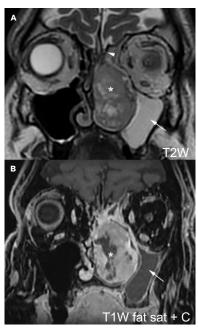

#### FIGURE 67

Coronal MRI shows a solid mass in the left nasal cavity (asterisk in a & b). (a) T2W: the lesion abuts the left cribriform plate which is still intact (arrowhead) and pushes the lamina papyracea laterally. (b) it enhances avidly after contrast with a small area of central necrosis. Retained secretions in the left maxillary sinus are indicated by arrow.



# CHAPTER OUTLINE:

Anatomy

Anatomical Variants

Diagnostic Imaging Techniques

Inflammatory and Infectious Lesions

**Malignant Tumours** 

/ Sinonasal Tumours

**Benign Tumours** 

Trauma

**Congenital Lesions** 

Take-Home Messages

References

# MODERN RAD<sup>\$</sup>OLOGY

# <=> CORE KNOWLEDGE

# / Lymphoma

Lymphoma (Fig. 68.) can be subdivided into Hodgkin's and Non-Hodgkin's lymphoma.

Hodgkin's lymphoma (HL) primarily involves the lymph nodes with only 5% arising in extranodal sites. It most often affects the lymph nodes of the neck and chest.

Non-Hodgkin's lymphoma (NHL) presents at extranodal sites in up to 30% of cases. Marginal zone lymphoma (a subtype of NHL) has an affinity for the orbit, salivary glands, larynx and thyroid gland. Diffuse large B cell lymphoma is commonly encountered in the paranasal sinuses, mandible, maxilla and Waldeyer ring.

The imaging modality of choice includes CT, PET CT and MRI (Fig. 68). These can suggest the diagnosis of a lymphoproliferative disorder but cannot distinguish HL from NHL. Furthermore, different subtypes of both HL and NHL exist which will dictate the treatment needed. A histological diagnosis is always warranted via core biopsy (normally ultrasound guided), in order to provide this information.

Contrast enhanced CT (CECT) is indicated for evaluation of cervical lymph nodes; the chest, including the mediastinum; the pelvic cavity; paranasal sinuses; and orbits. CT is also useful for detection of bone destruction involving the base of the skull, paranasal sinuses, and the mandible or maxilla.

**MRI** is useful to assess extranodal lymphoma, particularly when there is involvement of the orbit, thyroid, salivary glands, larynx, skull base, and to detect intracranial extension. It is also useful to demonstrate marrow infiltration of the spine which may not be apparent on a CT scan.

**PETCT** is used for pretreatment staging and to monitor treatment response.

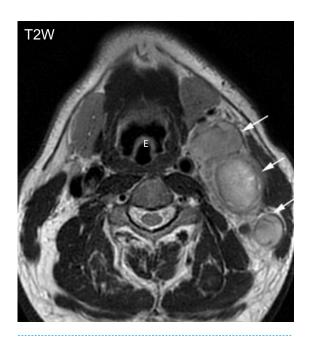

### **FIGURE 68**

Axial T2W MR sequence shows left sided pathological lymph nodes (arrows) spanning levels II and VA in a patient with histologically confirmed diffuse large B cell lymphoma.

# <∞> REFERENCE

Weber AL, Rahemtullah A, Ferry JA. Hodgkin and non-Hodgkin lymphoma of the head and neck: clinical, pathologic, and imaging evaluation. Neuroimaging Clin N Am. 2003 Aug;13(3):371-92. doi: 10.1016/s1052-5149(03)00039-x. PMID: 14631680.



# CHAPTER OUTLINE:

Anatomy

Anatomical Variants

Diagnostic Imaging Techniques

Inflammatory and Infectious Lesions

**Malignant Tumours** 

/ Lymphoma

**Benign Tumours** 

Trauma

**Congenital Lesions** 

Take-Home Messages

References

# MODERN RAD<sup>\$</sup>OLOGY

# / Thyroid Cancer

# Malignant thyroid lesions (Figs. 69-70) are classified as follows:

- Primary thyroid cancers
- Thyroid lymphoma (primary thyroid lymphoma or secondary thyroid involvement with lymphoma)
- Metastases to the thyroid (1%)
- / Squamous cell carcinoma (rare)

**Primary thyroid cancer** can be subclassified into papillary, follicular, medullary and anaplastic carcinoma. Papillary is the commonest type accounting for 60-80% of carcinomas and anaplastic the rarest form (1-2%).

The best imaging modality for assessment of the thyroid gland is ultrasound (US) followed by MRI.

# US:

# ADVANTAGES:

- Non-invasive
- + Widely available
- Helps guide minimally invasive procedures such as fine needle aspirations and core biopsies

# DISADVANTAGES:

- Operator dependent
- Unable to identify deep seated metastatic lymph nodes lying behind the manubrium sterni or behind the clavicle
- Unable to characterise retrosternal thyroid goiters

## FIGURE 69

16-year-old lady presenting with hard right neck lump confirmed to be papillary ca on cytology. US shows strongly hypoechoic lesion with microcalcifications (arrows) in the right thyroid lobe breaching the capsule and invading the strap muscles.

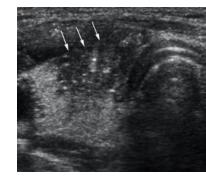

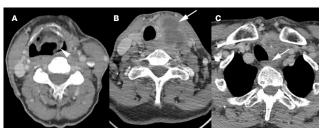

### FIGURE 70

66 y/o lady presenting with a rapidly growing mass over the left side of her neck and hoarseness. Axial CECT images show a medialised left aryepiglottic fold with effacement of the pyriform sinus indicative of vocal cord paralysis (arrowhead in A), a large necrotic mass replacing the left thyroid lobe and invading the strap muscles (arrow in B) and infiltrating the region of the left recurrent laryngeal nerve in the trachea-oesophageal groove (arrow in C). This was a histologically proven anaplastic thyroid carcinoma.

# <:>> REFERENCE

https://radiopaedia.org/articles/thyroid-malignancies Read More: https://www.ajronline.org/doi/full/10.2214/ajr.13.11673?mobileUi=0



# CHAPTER OUTLINE:

Anatomy

Anatomical Variants

Diagnostic Imaging Techniques

Inflammatory and Infectious Lesions

# **Malignant Tumours**

/ Thyroid Cancer

**Benign Tumours** 

Trauma

**Congenital Lesions** 

Take-Home Messages

References

Test Your Knowledge

**MRI:** is useful for the assessment of deep spread & lymph node staging.

64

**CT** is necessary in the presence of metastases, which are more common in follicular thyroid cancer (which tends to spread haematogenously to the bones and liver), as well as in medullary and anaplastic carcinomas. It can also be helpful to assess the degree of local extension, particularly when there is intrathoracic extension.

Thyroid imaging reporting and data system (TI-RADS) is a classification system based on US features to help categorise thyroid lesions into benign, borderline and malignant lesions (TI-RADS 1 being a normal thyroid gland, TI-RADS 6 representing biopsy proven malignancy).

Fine needle aspiration is a minimally invasive procedure which involves obtaining a sample from the thyroid nodule of concern, which can then be examined by the pathologist. US is performed to guide the needle. The procedure is contraindicated in patients with coagulopathy, which is refractory to treatment or who have a platelet disorder.

Radioiodine scan: There are two types, the diagnostic and post-therapy studies.

- Whole-body scan (WBS) with radioiodine (1311) is the most effective method for tumour detection, staging, and treatment planning. Iodine-131-WBS is useful for determining tumour differentiation on the basis of its avidity to iodine, identifying remnant thyroid tissue, and evaluating for distant metastatic disease. This scan is usually obtained before radioiodine therapy.
- The therapeutic scan again uses radioiodine I-131- as ablation therapy for patients post-thyroidectomy. This is because normally a surgeon performs a near total-thyroidectomy in order to preserve parathyroid function and because of the difficulty in location deeply seated thyroid tissue. The radioiodine scan can then be used to ablate the residual thyroid tissue.

**PET CT:** Most well-differentiated thyroid carcinomas (DTC) are relatively slowly growing and can be FDG negative. Therefore, the role of FDG PET/CT in the management of patients with DTC is primarily limited to postoperative follow-up. Because only 4–7% of patients with DTC present initially with distant metastasis, the routine use of an initial staging PET is not indicated. Although FDG PET does not provide information beyond that yielded by ultrasound for local preoperative assessment of thyroid cancer, several studies have reported that it has a sensitivity of up to 85% and specificity of up to 95% for distant metastases in patients with DTC (i.e., papillary and follicular carcinoma).

# <!> ATTENTION

 See also eBook chapter on Endocrine System

# <...> REFERENCE

TIRADS > refer to https://radiopaedia.org/articles/thyroid-imaging-reporting-and-data-system-ti-rads.

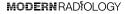



# CHAPTER OUTLINE:

Anatomy

Anatomical Variants

Diagnostic Imaging Techniques

Inflammatory and Infectious Lesions

# **Malignant Tumours**

/ Thyroid Cancer

**Benign Tumours** 

Trauma

**Congenital Lesions** 

Take-Home Messages

References

# / Multidisciplinary Tumour Boards

# <!> ATTENTION

The **importance of multidisciplinary tumour board (MDTB) meetings (Figs. 71-72)** cannot be overemphasised. They comprise a number of specialists including:

- Otorhinolaryngologist/head and neck surgeon
- Maxillofacial surgeon
- Medical oncologist
- Pathologist
- Radiologist & nuclear medicine physician
- Radiation oncologist

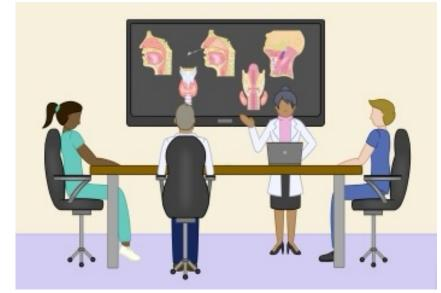

# And Neck

# CHAPTER OUTLINE:

Anatomy

Anatomical Variants

Diagnostic Imaging Techniques

Inflammatory and Infectious Lesions

# **Malignant Tumours**

/ Thyroid Cancer

**Benign Tumours** 

Trauma

**Congenital Lesions** 

Take-Home Messages

References

Test Your Knowledge

### **FIGURE 71**

The various medical specialists meet and discuss imaging and pathology findings, as well as patient management.

Tumour boards (MDTBs) constitute the **gold standard management strategy** for head and neck squamous cell carcinoma patients but not only. They are successfully implemented in the management of other non-malignant head and neck pathologies including indeterminate thyroid lesions, neurogenic tumours of the head and neck, odontogenic tumours, vascular malformations of the neck and face and many more!

# <!> ATTENTION

Clinical radiologists are **pivotal members of MDTB meetings**. Radiology incorporates both diagnostic and interventional radiologists, It is central to the diagnostic process along with the histopathologist and is thus crucial in reaching a diagnosis, thereby actively guiding management and treatment options.

A study published in 2002 already showed that when head and neck cancer patients referred from tertiary centers were rediscussed at the MDTB and their cross-sectional imaging studies were re-assessed by a specialised head and neck radiologist, this **significantly impacted tumour staging and prognosis** (Loevner et al, 2002).

Another more recent study published in 2020 demonstrated a positive impact of MDTBs on head and neck cancer patients with **improved** overall survival and disease specific survival (Liu et al, 2020).

# <:>> REFERENCE

Loevner LA, Sonners AI, Schulman BJ, Slawek K, Weber RS, Rosenthal DI, Moonis G, Chalian AA. Reinterpretation of cross-sectional images in patients with head and neck cancer in the setting of a multidisciplinary cancer center. AJNR Am J Neuroradiol. 2002 Nov-Dec;23(10):1622-6. PMID: 12427610; PMCID: PMC8185819. Liu JC, Kaplon A, Blackman E, Miyamoto C, Savior D, Ragin C. The impact of the multidisciplinary tumor board on head and neck cancer outcomes. Laryngoscope. 2020 Apr;130(4):946-950. doi: 10.1002/lary.28066. Epub 2019 May 16. PMID: 31095740; PMCID: PMC7868105.

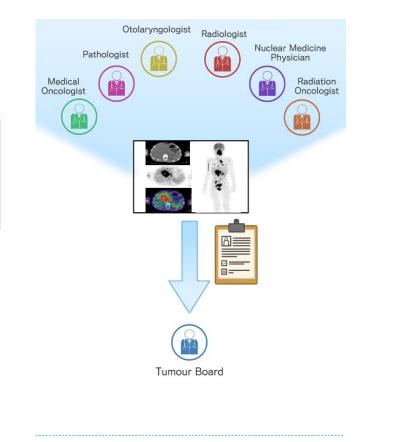

# MODERN RADYOLOGY



## CHAPTER OUTLINE:

Anatomy

Anatomical Variants

Diagnostic Imaging Techniques

Inflammatory and Infectious Lesions

# **Malignant Tumours**

/ Thyroid Cancer

**Benign Tumours** 

Trauma

**Congenital Lesions** 

Take-Home Messages

References

Test Your Knowledge

#### **FIGURE 72**

Schematic diagram depicting the members of a head and neck oncology multidisciplinary tumour board.

Head and Neck Imaging

# CHAPTER OUTLINE:

Anatomy

**Anatomical Variants** 

Diagnostic Imaging Techniques

Inflammatory and Infectious Lesions

Malignant Tumours

**Benign Tumours** 

Trauma

**Congenital Lesions** 

Take-Home Messages

References

Test Your Knowledge

# / Benign Tumours

Lipoma

Lipomas are benign neoplasms composed of mature fat. 15% occur in the head and neck and up to 5% can be multiple.

**US** can be used as the initial investigation to assess these lesions. This will demonstrate a well-defined, compressible mass with no internal vascularity.

# <!> ATTENTION

US should be integrated with CT or MRI as the latter two modalities are superior at demonstrating fat content and excluding complex internal features, i.e., enhancing solid tumour components or thick internal septations. In addition, they identify deep spread. The presence of solid or enhancing components at imaging suggest a liposarcoma.

CT and MRI (Fig.73) are also necessary for anatomical lesion delineation when surgery is being considered, particularly to identify the relationship to key structures, e.g., the accessory nerve in the case of posterior triangle lipomas.

**PET CT** has no role in imaging a lipoma and will not show any uptake. The presence of uptake on PET should raise the concern of a liposarcoma.

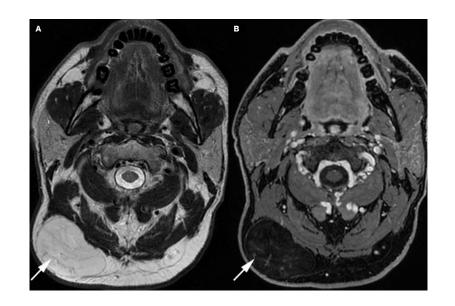

# FIGURE 73

Axial T2W (a) and fat suppressed T1 post-contrast (b) MR images show a lipomatous mass (arrows) in the right posterior neck with no complex features such as suspicious internal enhancement or nodularity. Features are in keeping with a subcutaneous lipoma.



#### CHAPTER OUTLINE:

Anatomy

**Anatomical Variants** 

Diagnostic Imaging Techniques

Inflammatory and Infectious Lesions

Malignant Tumours

**Benign Tumours** 

/ Lipoma

Trauma

**Congenital Lesions** 

Take-Home Messages

References



# / Schwannoma

Vestibular schwannomas, also called acoustic neuromas (Figs. 74-76) represent 75% - 90% of cerebellopontine angle masses. Their yearly incidence is about 1 in 100,000 population.

Most solitary lesions are sporadic. The presence of **bilateral** vestibular schwannomas is pathognomonic for **neurofibromatosis type 2**.

# <!> ATTENTION

Vestibular schwannomas typically present with adult-onset sensorineural hearing loss or non-pulsatile tinnitus.

MRI with contrast is the examination method of choice.

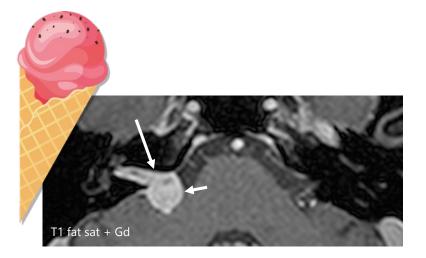

## FIGURE 74

Vestibular schwannoma presenting as an enhancing internal auditory canal mass (long arrow) extending into the cerebello-pontine angle (short arrow) with a characteristic **ice-cream-on-cone appearance**.

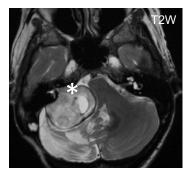

# FIGURE 75

Large vestibulocochlear schwannoma (asterisk) causing severe compression of the cerebellum and pons.

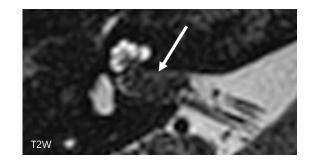



# CHAPTER OUTLINE:

Anatomy

Anatomical Variants

Diagnostic Imaging Techniques

Inflammatory and Infectious Lesions

Malignant Tumours

**Benign Tumours** 

/ Schwannoma

Trauma

**Congenital Lesions** 

Take-Home Messages

References

Test Your Knowledge

# FIGURE 76

Intracanalicular schwannoma limited to the internal auditory canal.

Schwannomas (Figs. 77-79) can be located anywhere in the head and neck, some examples including:

- Oral cavity arising from the lingual nerve.
  (Fig. 77)
- Posterior triangle of the neck (involving the brachial plexus (Fig. 78)
- Carotid space (involving any of the cranial nerves IX-XII and the sympathetic chain) at the level of the oropharynx or nasopharynx or more caudally at the level of the thyroid gland (Fig. 79)
- Parotid gland (arising from the facial nerve)

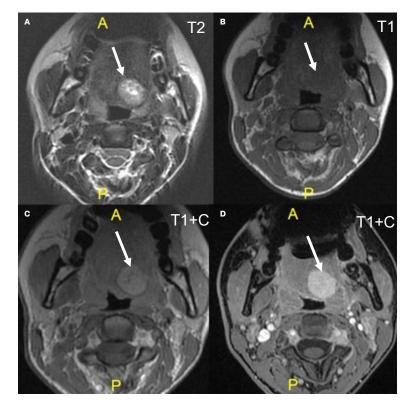

#### FIGURE 77

Lingual nerve schwannoma (A) Axial T2W, (B) T1, (C) T1 post-contrast and (D) fat suppressed T1 post-contrast, demonstrating a lingual schwannoma (arrows) on the left side of the tongue. A = anterior. P= posterior.





# CHAPTER OUTLINE:

Anatomy

**Anatomical Variants** 

Diagnostic Imaging Techniques

Inflammatory and Infectious Lesions

Malignant Tumours

**Benign Tumours** 

/ Schwannoma

Trauma

**Congenital Lesions** 

Take-Home Messages

References

Test Your Knowledge

# <!> ATTENTION

The best imaging modality for the assessment of schwannomas and for distinguishing them from other lesions is MRI before and after iv. contrast administration.

# >=< FURTHER KNOWLEDGE

# MODERN RAD OLOGY

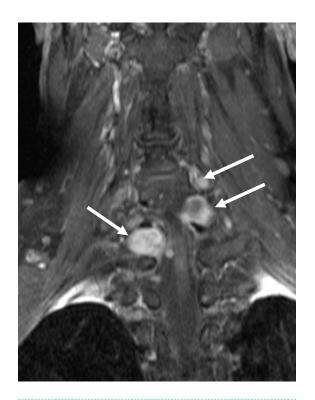

#### FIGURE 78

Brachial plexus schwannomas. Also sometimes referred to as peripheral nerve sheath tumours, the lesions appear as well-circumscribed fusiform masses (arrows) along the course of the brachial plexus and can also exhibit neural foraminal extension. This patient had neurofibromatosis type 2.

### FIGURE 79

Schwannoma of the cervical sympathetic chain is a benign mass. The above image is an axial T2W MR image demonstrating a typical target sign (characteristic of neurogenic tumours) of the schwannoma (arrow).



Head and Neck Imaging

# CHAPTER OUTLINE:

Anatomy

Anatomical Variants

Diagnostic Imaging Techniques

Inflammatory and Infectious Lesions

Malignant Tumours

**Benign Tumours** 

/ Schwannoma

Trauma

**Congenital Lesions** 

Take-Home Messages

References



#### CHAPTER OUTLINE:

Anatomy

Anatomical Variants

Diagnostic Imaging Techniques

Inflammatory and Infectious Lesions

Malignant Tumours

**Benign Tumours** 

/ Paraganglioma

Trauma

**Congenital Lesions** 

Take-Home Messages

References

Test Your Knowledge

### / Paraganglioma

Paragangliomas are tumours originating from neuroendocrine cells which are distributed throughout the body. Being related to the autonomic nervous system they can exhibit sympathetic or parasympathetic function depending on their location in the body and whether they have secretory function. They are mainly located in the adrenal medulla, the paravertebral space and the head and neck.

Paragangliomas in the head and neck may present with cranial nerve palsies due to mass effect, a neck mass or tinnitus.

Parasympathetic paragangliomas are predominantly found in the head and neck. They are typically non-secretory. They include:

- **Carotid body** paraganglioma (**Fig. 80**)
- Glomus vagale paraganglioma
- Glomus tympanicum paraganglioma

#### <!> ATTENTION

 See also eBook chapter on Endocrine System

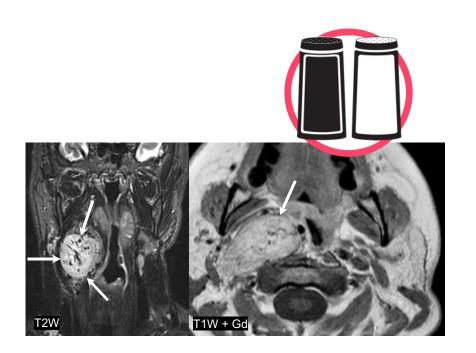

#### FIGURE 80

MR images show a paraganglioma (arrows) in the right carotid space with a very bright signal on T2, avidly enhancing after administration of contrast and with numerous internal low signal areas (flow-voids) due to enlarged intratumoural vessels giving it a characteristic salt and pepper appearance.

#### <=> CORE KNOWLEDGE

- Carotid body tumours arise from the paraganglion cells of the carotid body. Also known as chemodectomas, the tumours present as a slowly growing, painless, pulsatile masses. Catecholamine–secreting paragangliomas are rare.
- The CT and MR appearances are pathognomonic because carotid body tumours characteristically splay the external and internal carotid arteries causing the "lyre sign" (Fig. 81). Carotid body paragangliomas are exquisitely vascular, thus demonstrating avid enhancement and flow voids on MRI (Fig. 80). Flow voids correspond to flow-related signal loss at MRI due to flowing blood with high velocity in patent vessels.
- **Bilateral lesions** may occur in 5-10% of cases and are common in inherited endocrine syndromes.

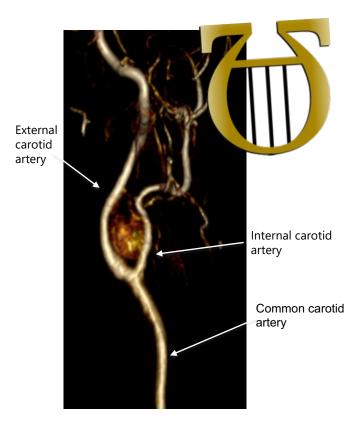

#### Head and Neck Imaging

#### CHAPTER OUTLINE:

Anatomy

Anatomical Variants

Diagnostic Imaging Techniques

Inflammatory and Infectious Lesions

Malignant Tumours

**Benign Tumours** 

/ Paraganglioma

Trauma

**Congenital Lesions** 

Take-Home Messages

References

Test Your Knowledge

#### FIGURE 81

Carotid body tumours have a characteristic appearance on angiographic studies often described as the "lyre" sign as shown on this MRI angiography image.

#### MODERN RADIOLOGY

#### <=> CORE KNOWLEDGE

### / Pleomorphic Adenoma

#### <!> ATTENTION

These are **the most common salivary gland tumours**. They also account for 70-80% of benign salivary gland tumours. The parotid gland is the most commonly affected gland. The are less common in the smaller salivary glands (the letter having a higher predilection for malignant lesions).

Patients usually present with a smooth, painless, enlarging mass. They are associated with a small risk of malignant transformation into a carcinoma ex-pleomorphic adenoma, the risk rising to 9.5% after 15 years, therefore surgical excision is necessary.

While US can be used to identify the presence of an intraparotid lesion, the imaging findings are non-specific however it is useful in guiding fine needle aspiration cytology or biopsy.

MRI is the gold standard imaging modality for the following reasons:

- 1. It allows better characterisation of the lesion (Fig. 82) and identification of any malignant features
- 2. Can identify whether there is involvement of the deep lobe of the parotid gland, which would imply a total parotidectomy with potential risk of damage to the facial nerve
- It has a high diagnostic performance to detect recurrent disease. While the risk of recurrence is small if total parotidectomy is performed, the risk is high if only enucleation was done initially

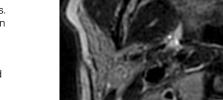

#### FIGURE 82

Axial MR image shows a lobulated lesion which is very hyperintense vs very bright on T2, involving both deep and superficial lobes. The bright signal on T2 is characteristic of pleomorphic adenomas, although schwannomas and haemangiomas can also have a high signal on T2.

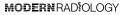



#### CHAPTER OUTLINE:

Anatomy

Anatomical Variants

Diagnostic Imaging Techniques

Inflammatory and Infectious Lesions

Malignant Tumours

**Benign Tumours** 

 Pleomorphic Adenoma

Trauma

**Congenital Lesions** 

Take-Home Messages

References

/ Head and Neck Imaging

#### CHAPTER OUTLINE:

Anatomy

Anatomical Variants

Diagnostic Imaging Techniques

Inflammatory and Infectious Lesions

Malignant Tumours

**Benign Tumours** 

Trauma

**Congenital Lesions** 

Take-Home Messages

References

Test Your Knowledge

# / Trauma

### / Temporal Bone

Approximately 14-22% of patients with fractures of the skull will suffer from fractures of the temporal bone. About 90% of adults with temporal bone fractures also have intracranial injuries.

#### <!> ATTENTION

Temporal bone fractures (Fig. 83) mav either run parallel to the long axis of the petrous bone (longitudinal fracture) or they may run perpendicular to it (transverse fracture). Longitudinal fractures are more common than transverse fractures. A combination of both fracture types may also occur (comminuted fractures).

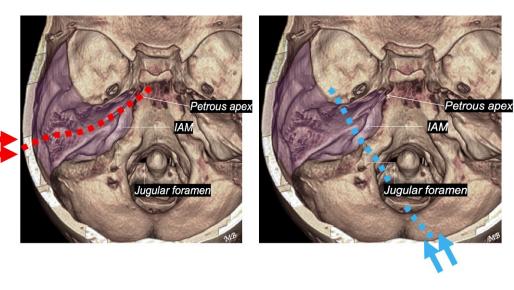

#### FIGURE 83

Illustration of the mechanisms leading to temporal bone fractures. These are 3D reconstructions (view from above) of a CT of the skull. The left temporal bone is highlighted in purple. Internal auditory meatus (IAM). In longitudinal fractures (red dashed line), the line of force (red arrows) runs from lateral to lateral. In transverse fractures (blue dashed line), it runs roughly from posterior to anterior (blue arrows).

#### MODERN RADIOLOGY



#### CHAPTER OUTLINE:

Anatomy

Anatomical Variants

Diagnostic Imaging Techniques

Inflammatory and Infectious Lesions

Malignant Tumours

**Benign Tumours** 

#### Trauma

/ Temporal Bone

**Congenital Lesions** 

Take-Home Messages

References

#### <=> CORE KNOWLEDGE

Temporal bone fractures can also be classified depending on **involvement of the bony labyrinth** (otic capsule). When the fracture involves the ossicles, inner ear and facial nerve, the patient may present with hearing loss, vertigo and or facial nerve paralysis.

High resolution (thin slice) non-contrast CT scan (Figs. 84-85) is indicated for:

- Delineation of the fracture line in relation to the bony labyrinth (cochlea, semicircular canals and vestibule) and facial nerve
- Detection of ossicular dislocation
- Identification of air in the cranial cavity (pneumocephalus), temporal fossa and temporomandibular joint
- Identification of fluid in the mastoid air cells, middle ear and external auditory canal

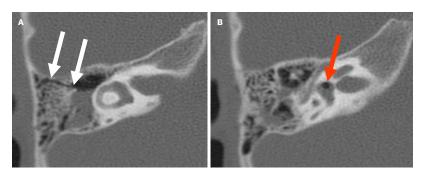

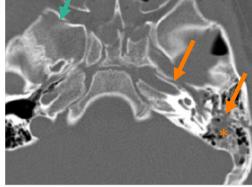

#### FIGURE 85

Longitudinal fracture of the left temporal bone (orange arrows) extending into the contralateral sphenoid bone (green arrow). Note fluid (asterisk) in the mastoid air cells and in the middle ear cavity due to hemotympanum.



#### CHAPTER OUTLINE:

Anatomy

Anatomical Variants

Diagnostic Imaging Techniques

Inflammatory and Infectious Lesions

Malignant Tumours

**Benign Tumours** 

#### Trauma

/ Temporal Bone

**Congenital Lesions** 

Take-Home Messages

References

Test Your Knowledge

#### FIGURE 84

High resolution unenhanced CT of the temporal bones. (A) Longitudinal fracture (white arrows) of the right temporal bone with involvement of the otic capsule and pneumolabyrinth in (B). The red arrow points at an air bubble in the vestibule.



#### MODERN RADIOLOGY

#### CORE KNOWLEDGE

#### MODERN RADIOLOGY

### / Larynx

<=>

Laryngeal trauma is uncommon but when encountered, it usually occurs in the following settings:

- Following blunt trauma (particularly motor vehicle accidents)
- Strangulation or hanging
- Penetrating injury, such as knife or gunshot wound
- Post-endotracheal intubation
- After sneezing with a closed mouth

It can occur in association with other injuries such as fractures of the skull base and cervical spine, as well as thoracic and abdominal injuries.

Symptoms include hoarseness, laryngeal pain, dyspnoea, dysphagia, stridor, haemoptysis and subcutaneous emphysema.

Post-contrast CT (Fig. 86) is the best imaging modality in this regard. It enables assessment of the laryngeal cartilages and great vessels of the neck. The presence of a haematoma is highly suggestive of laryngeal fractures. CT is also necessary to grade the laryngeal injury (Schaefer system) for prognostication and management purposes.

#### <!> ATTENTION

A history of trauma is key to reach the correct differential diagnosis and injury may be subtle, so a high index of suspicion is of paramount importance.

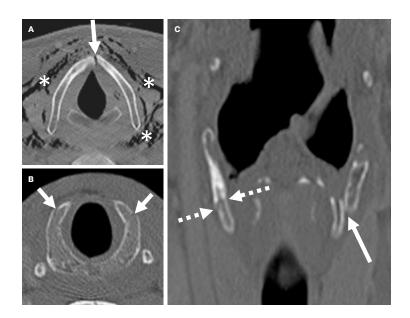

#### FIGURE 86

Three different patients with laryngeal trauma detected by CT. (A): Unstable midline fracture of the thyroid cartilage. Note massive soft tissue emphysema (air in the soft tissues of the neck indicated by asterisks). (B): Subtle, non-displaced bilateral fractures of the cricoid cartilage (arrows). (C): Bilateral fracture of the thyroid cartilage with a left inferiorly displaced fragment (solid arrow) and a right non-displaced fracture line (dashed arrows)



#### CHAPTER OUTLINE:

Anatomy

Anatomical Variants

Diagnostic Imaging Techniques

Inflammatory and Infectious Lesions

Malignant Tumours

**Benign Tumours** 

#### Trauma

/ Larynx

**Congenital Lesions** 

Take-Home Messages

References

Head and Neck Imaging

#### CHAPTER OUTLINE:

Anatomy

**Anatomical Variants** 

Diagnostic Imaging Techniques

Inflammatory and Infectious Lesions

Malignant Tumours

**Benign Tumours** 

Trauma

**Congenital Lesions** 

Take-Home Messages

References

Test Your Knowledge

# / Congenital Lesions

#### <=> CORE KNOWLEDGE

### / Branchial Cleft Cysts

Branchial cleft anomalies are congenital lesions resulting from persisting branchial clefts or pouches.

 see also eBook chapter on Pediatric Radiology.

#### <!> ATTENTION

As most branchial cyst anomalies are seen in **children and young adults**, the identification of a purely cystic lesion at ultrasonography, CT or MRI in the appropriate clinical context is pathognomonic.

However, in **patients** > **40 years**, the differential diagnosis includes a cystic metastasis (e.g., from squamous cell carcinoma, especially HPV positive oropharyngeal cancer)

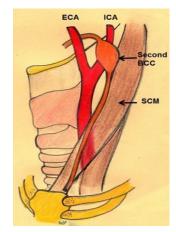

#### FIGURE 88

Schematic illustration of the anatomic location of 2<sup>nd</sup> branchial arch anomalies. Drawing courtesy: Bela Purohit, MD, National Neuroscience Institute, Singapore. Branchial cleft anomalies comprise **cysts**, **fistulae or sinuses**. Cysts are the most common branchial cleft anomalies, and second branchial cleft cysts are the most common of all (>90%).

Second branchial cleft cysts (Fig. 87) can occur anywhere along the course of the second branchial arch (tonsills, parapharyngeal space, between the internal and external carotid arteries, along the anterior border of the sternocleidomastoid muscle, and skin opening). The most common location is posteriorly to the submandibular gland below the mandibular angle (Fig. 88).

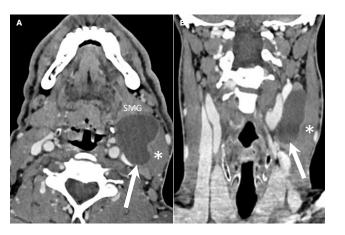

#### FIGURE 87

Well-circumscribed cystic lesion with low attenuation values and thin walls on axial (a) and coronal reconstructed images (b) from a CECT (arrows) in typical location for a 2<sup>nd</sup> branchial arch cyst. Submandibular gland (SMG). Sternocleidomastoid muscle (\*).



#### CHAPTER OUTLINE:

Anatomy

Anatomical Variants

Diagnostic Imaging Techniques

Inflammatory and Infectious Lesions

Malignant Tumours

**Benign Tumours** 

Trauma

Congenital Lesions / Branchial Cleft Cysts Take-Home Messages References Test Your Knowledge

#### CORE KNOWLEDGE <=>

### Thyroglossal Duct Cysts

Thyroglossal duct cyst (TGDC) is a cystic remnant of the embryologic thyroglossal duct (Figs. 89-90). It is the most common type of congenital neck cyst and pediatric neck mass. TGDCs typically present as midline neck masses in young patients (characteristically < 10 years of age). Patients tend to present with recurrent, intermittent swelling, usually following an upper respiratory tract infection

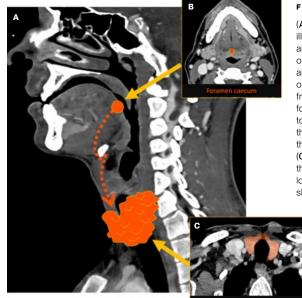

#### FIGURE 90

(A) Schematic illustration of the anatomic location of TGDCs. The anatomic position of the cyst extends from the area of the foramen caecum (B) to the area around the final position of the thyroid gland (C). A and B indicate the anatomic locations of the TGC shown in Fig. 90.

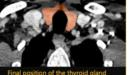

#### to confirm the presence of TGDC and of a normal thyroid gland. MRI is used in the context of infection or if the diagnosis is equivocal.

FIGURE 89

(<1% of cases).

<!> ATTENTION

If there is a rapidly enlarging mass, think of infection or rarely differentiated thyroid carcinoma

Imaging modalities: In children, US is performed

Two different patients with TGDCs. The patient in (A) had several episodes of midline neck swelling. A cystic lesion (asterisk) with thickened walls (arrows) due to recurrent infection is seen. The patient in (B), (T2W image) has a small, slightly offline thyroglossal cyst (arrow). The anatomic positions of the cysts in images a and b are indicated in the figure on the left as A and B. respectively.

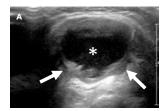

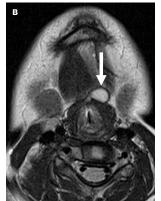



#### CHAPTER OUTLINE:

Anatomy

Anatomical Variants

**Diagnostic Imaging** Techniques

Inflammatory and Infectious Lesions

Malignant Tumours

**Benign Tumours** 

Trauma

#### **Congenital Lesions**

/ Thyroglossal Duct Cvsts

Take-Home Messages

References

Test Your Knowledge

82

### / Take-Home Messages

- Head and Neck Radiology is an exciting and rewarding subspecialty of radiology.
- A thorough knowledge of the radiological anatomy is crucial to understand pathology and to formulate differential diagnoses.
- Knowledge and familiarity with all imaging modalities and their respective roles is crucial.
   Like other radiological specialties, radiation protection principles need to be adhered to.
- CT, MRI, ultrasonography (US) and PET CT are essential in a variety of clinical situations as they allow not only a precise diagnosis but also a detailed assessment of the anatomical location facilitating treatment planning and follow-up.

- / Head and Neck radiologists work closely with ENT surgeons, oncologists, maxillo-facial surgeons, pathologists, radiation oncologists, dentists and other medical and para-medical specialties.
- / Head and neck radiologists are pivotal within multidisciplinary teams and play an important role in the holistic management of benign and malignant ENT conditions.



#### CHAPTER OUTLINE:

Anatomy

Anatomical Variants

Diagnostic Imaging Techniques

Inflammatory and Infectious Lesions

Malignant Tumours

**Benign Tumours** 

Trauma

**Congenital Lesions** 

**Take-Home Messages** 

References

### / References

- Mahmood F. Mafee, Galdino E. Valvassori, Minerva Becker (2005). Imaging of the Head and Neck 2<sup>nd</sup> edn. Thieme Medical Publishers; Stuttgart, Germany.
- Bernadette Koch, Bronwyn E. Hamilton, Patricia Hudgins, H. Ric Harnsberger (2017). Diagnostic Imaging: Head and Neck, 3<sup>rd</sup> edn. Elsevier, Philadelphia.
- Wolfgang Dähnert. (2003). Radiology Review Manual 7<sup>th</sup> edn. Wolters Kluwer.
- Harold Ellis, Vishy Mahadevan (2010). Clinical Anatomy: Applied Anatomy for Students and Junior Doctors 12<sup>th</sup> edn. Wiley-Blackwell.
- Paul Butler, Adam Mitchell, Jeremiah C. Healy (2012). Applied Radiological Anatomy 2<sup>nd</sup> edn. Cambridge University Press.
- Page 33: https://radiopaedia.org/articles/aberrant-right-subclavian-artery
- Page 33: Wasserman JM, Sclafani SJ, Goldstein NA. 2006. Intraoperative evaluation of a pulsatile oropharyngeal mass during adenotonsillectomy. Int J Pediatr Otorhinolaryngol. 70(2):371-5. doi: 10.1016/j.ijporl.2005.07.002. Epub 2005 Aug 19. PMID: 16112205.
- Page 45: Lecchi M, Fossati P, Elisei F, Orecchia R, Lucignani G. 2008. Current concepts on imaging in radiotherapy. Eur J Nucl Med Mol Imaging. 35(4):821-37. doi: 10.1007/s00259-007-0631-y. Epub 2007 Oct 31. PMID: 17972074.
- Page 45: Clinical indications for positron emission tomography. Oxford University Hospitals. 2003. National Health Service, UK. https://www.ouh.nhs.uk/services/referrals/radiology/documents/clinical-indications-PET-CT.pdf

- / Page 51: Capps EF, Kinsella JJ, Gupta M, Bhatki AM, Opatowsky MJ. 2010. Emergency imaging assessment of acute, nontraumatic conditions of the head and neck. Radiographics. 30(5):1335-52. doi: 10.1148/rg.305105040. Erratum in: Radiographics. 2011 Jan-Feb;31(1):316. PMID: 20833854.
- Page 62: Hasnaoui J, Anajar S, Tatari M, et al. (2017). Carcinosarcoma of the maxillary sinus: A rare case report. Ann Med Surg (Lond).
- / Page 63: Weber AL, Rahemtullah A, Ferry JA. (2003). Hodgkin and non-Hodgkin lymphoma of the head and neck: clinical, pathologic, and imaging evaluation. Neuroimaging Clin N Am. 13(3):371-92. doi: 10.1016/s1052-5149(03)00039-x. PMID: 14631680.
- / Page 63: Marcus C, Whitworth PW, Surasi DS, Pai SI, Subramaniam RM. (2014). PET/CT in the management of thyroid cancers. AJR Am J Roentgenol. 202(6):1316-29. doi: 10.2214/AJR.13.11673. PMID: 24848831.
- / Page 64: https://radiopaedia.org/articles/thyroid-malignancies
- / Page 65: TIRADS > refer to https://radiopaedia.org/articles/thyroid-imaging-reporting-and-data-system-ti-rads.
- / Page 67: Loevner LA, Sonners AI, Schulman BJ, Slawek K, Weber RS, Rosenthal DI, Moonis G, Chalian AA. (2002). Reinterpretation of cross-sectional images in patients with head and neck cancer in the setting of a multidisciplinary cancer center. AJNR Am J Neuroradiol. 23(10):1622-6. PMID: 12427610; PMCID: PMC8185819.
- Slide 67: Liu JC, Kaplon A, Blackman E, Miyamoto C, Savior D, Ragin C. (2019). The impact of the multidisciplinary tumor board on head and neck cancer outcomes. Laryngoscope.130(4):946-950. doi: 10.1002/lary.28066. Epub May 16. PMID: 31095740; PMCID: PMC7868105.



#### CHAPTER OUTLINE:

Anatomy

Anatomical Variants

Diagnostic Imaging Techniques

Inflammatory and Infectious Lesions

**Malignant Tumours** 

Benign Tumours

Trauma

**Congenital Lesions** 

Take-Home Messages

#### References

Head and Neck Imaging

#### CHAPTER OUTLINE:

Anatomy

Anatomical Variants

Diagnostic Imaging Techniques

Inflammatory and Infectious Lesions

Malignant Tumours

**Benign Tumours** 

Trauma

**Congenital Lesions** 

Take-Home Messages

References

**Test Your Knowledge** 

#### Head and Neck Imaging

#### CHAPTER OUTLINE:

1	The ostiomeatal complex is a critical anatomical region in the paranasal sinuses which drains the:	Anatomy
		Anatomical Variants
		Diagnostic Imaging Techniques
	Frontal sinus	Inflammatory and Infectious Lesions
	Sphenoid sinus	Malignant Tumours
	Posterior ethmoid sinus	Benign Tumours Trauma
	Anterior ethmoid air cells	Congenital Lesions
	(multiple answers can be correct)	Take-Home Messages
		References
		Test Your Knowledge

#### Head and Neck Imaging

#### CHAPTER OUTLINE:

Anatomy

Anatomical Variants

Diagnostic Imaging Techniques

Inflammatory and Infectious Lesions

Malignant Tumours

**Benign Tumours** 

Trauma

**Congenital Lesions** 

Take-Home Messages

References

**Test Your Knowledge** 

- The ostiomeatal complex is a critical anatomical region in the paranasal sinuses which drains the:
  - Frontal sinus
  - □ Sphenoid sinus
  - Posterior ethmoid sinus
  - Anterior ethmoid air cells

<?> QUESTION

### / Test Your Knowledge

- Regarding salivary gland tumours, which of the following is correct?:
  - Most neoplasms within the parotid gland are malignant
  - Pleomorphic adenoma is mostly found within the submandibular glands
  - □ Facial palsy is invariably present in parotid pleomorphic adenoma
  - □ Tumours of the sublingual glands are mostly malignant



#### CHAPTER OUTLINE:

Anatomy

**Anatomical Variants** 

Diagnostic Imaging Techniques

Inflammatory and Infectious Lesions

Malignant Tumours

**Benign Tumours** 

Trauma

**Congenital Lesions** 

Take-Home Messages

References

<?> ANSWER

### / Test Your Knowledge



- Regarding salivary gland tumours, which of the following is correct?:
  - Most neoplasms within the parotid gland are malignant
  - Pleomorphic adenoma is mostly found within the submandibular glands
  - □ Facial palsy is invariably present in parotid pleomorphic adenoma
  - Tumours of the sublingual glands are mostly malignant



#### CHAPTER OUTLINE:

Anatomy

**Anatomical Variants** 

Diagnostic Imaging Techniques

Inflammatory and Infectious Lesions

Malignant Tumours

**Benign Tumours** 

Trauma

**Congenital Lesions** 

Take-Home Messages

References

#### Head and Neck Imaging

#### CHAPTER OUTLINE:

Anatomy Anatomical Variants **Diagnostic Imaging** Techniques Inflammatory and Infectious Lesions Malignant Tumours **Benign Tumours** Trauma **Congenital Lesions** Take-Home Messages References **Test Your Knowledge** 

### / Test Your Knowledge

<?> QUESTION

- With respect to the role of a staging
  fully body CT in the diagnostic work-up of patients with thyroid cancer:
  - □ Is indicated in all thyroid cancer cases irrespective of tumour size
  - □ Is not indicated in assessment of anaplastic thyroid cancer
  - □ Is indicated in cases of advanced follicular thyroid cancer
  - Has a sensitivity and specificity comparable to US for assessment of discrete malignant thyroid nodules

90

#### Head and Neck Imaging

#### CHAPTER OUTLINE:

Anatomy Anatomical Variants **Diagnostic Imaging** Techniques Inflammatory and Infectious Lesions Malignant Tumours **Benign Tumours** Trauma **Congenital Lesions** Take-Home Messages References **Test Your Knowledge** 

### / Test Your Knowledge

<?> ANSWER

With respect to the role of a staging
 fully body CT in the diagnostic work-up of patients with thyroid cancer:

- □ Is indicated in all thyroid cancer cases irrespective of tumour size
- □ Is not indicated in assessment of anaplastic thyroid cancer
- Is indicated in cases of advanced follicular thyroid cancer
- Has a sensitivity and specificity comparable to US for assessment of discrete malignant thyroid nodules

<?> QUESTION

### Regarding imaging of lipomas:

- US should be integrated with CT or MRI to allow more accurate assessment
- May demonstrate internal vascularity at US during Doppler assessment
- Accurate anatomical delineation of lipomas can be adequately achieved with US even when large
- Solid or enhancing components at CT or MRI suggest a liposarcoma

(multiple answers can be correct)



#### CHAPTER OUTLINE:

Anatomy

**Anatomical Variants** 

Diagnostic Imaging Techniques

Inflammatory and Infectious Lesions

Malignant Tumours

**Benign Tumours** 

Trauma

**Congenital Lesions** 

Take-Home Messages

References

<?> ANSWER

### Regarding imaging of lipomas:

- US should be integrated with CT or MRI to allow more accurate assessment
- May demonstrate internal vascularity at US during Doppler assessment
- □ Accurate anatomical delineation of lipomas can be adequately achieved with US even when large
- Solid or enhancing components at CT or MRI suggest a liposarcoma



#### CHAPTER OUTLINE:

Anatomy

Anatomical Variants

Diagnostic Imaging Techniques

Inflammatory and Infectious Lesions

Malignant Tumours

**Benign Tumours** 

Trauma

**Congenital Lesions** 

Take-Home Messages

References

#### Head and Neck Imaging

#### CHAPTER OUTLINE:

Which of the following anatomical levels	Anatomy
refer to pathological lymph nodes in	Anatomical Variants
the posterior triangle of the neck:	Diagnostic Imaging Techniques
	Inflammatory and Infectious Lesions
	Malignant Tumours
	Benign Tumours
	Trauma
	Congenital Lesions
	Take-Home Messages
	References
	Test Your Knowledge

#### Head and Neck Imaging

#### CHAPTER OUTLINE:

Which of the following anatomical levels refer to pathological lymph nodes in the posterior triangle of the neck:		Anatomy
		Anatomical Variants
		Diagnostic Imaging Techniques
	level l	Inflammatory and Infectious Lesions
	level II	Malignant Tumours
		Benign Tumours
	level V	Trauma
	level VI	Congenital Lesions
		Take-Home Messages
		References
		Test Your Knowledge

<?> QUESTION

- Regarding sinonasal pathology:
  - □ In cases of acute, complicated sinusitis, CT is sufficient to exclude intracranial complications
  - □ When dealing with sinonasal malignancy, MRI is superior to CT for tumour characterisation because of its superior contrast resolution
  - □ CBCT and conventional CT are equally useful in the work-up of patients with chronic rhinosinusitis
  - Plan radiographs are still routinely employed for the diagnosis of sinonasal pathology

(multiple answers can be correct)

Head and Neck Imaging

#### CHAPTER OUTLINE:

Anatomy

Anatomical Variants

Diagnostic Imaging Techniques

Inflammatory and Infectious Lesions

Malignant Tumours

**Benign Tumours** 

Trauma

**Congenital Lesions** 

Take-Home Messages

References

<?> ANSWER

- Regarding sinonasal pathology:
  - □ In cases of acute, complicated sinusitis, CT is sufficient to exclude intracranial complications
  - When dealing with sinonasal malignancy, MRI is superior to CT for tumour characterisation because of its superior contrast resolution
  - CBCT and conventional CT are equally useful in the work-up of patients with chronic rhinosinusitis
  - Plan radiographs are still routinely employed for the diagnosis of sinonasal pathology

(multiple answers can be correct)

Head and Neck Imaging

#### CHAPTER OUTLINE:

Anatomy

Anatomical Variants

Diagnostic Imaging Techniques

Inflammatory and Infectious Lesions

Malignant Tumours

**Benign Tumours** 

Trauma

**Congenital Lesions** 

Take-Home Messages

References

#### <?> QUESTION



- □ is an anterior ethmoid air cell
- □ is often symptomatic
- □ is intimately related to the carotid artery and optic nerve
- □ is usually associated with nasal septal deviation

Head and Neck Imaging

#### CHAPTER OUTLINE:

Anatomy

**Anatomical Variants** 

Diagnostic Imaging Techniques

Inflammatory and Infectious Lesions

Malignant Tumours

**Benign Tumours** 

Trauma

**Congenital Lesions** 

Take-Home Messages

References

<?> ANSWER

### / Test Your Knowledge



#### CHAPTER OUTLINE:

Anatomy

**Anatomical Variants** 

Diagnostic Imaging Techniques

Inflammatory and Infectious Lesions

Malignant Tumours

**Benign Tumours** 

Trauma

**Congenital Lesions** 

Take-Home Messages

References

**Test Your Knowledge** 

## Paragangliomas of the head and neck region:

- □ is an anterior ethmoid air cell
- □ is often symptomatic
- is intimately related to the carotid artery and optic nerve
- □ is usually associated with nasal septal deviation

<?> QUESTION

### / Test Your Knowledge



#### CHAPTER OUTLINE:

Anatomy

Anatomical Variants

Diagnostic Imaging Techniques

Inflammatory and Infectious Lesions

Malignant Tumours

**Benign Tumours** 

Trauma

**Congenital Lesions** 

Take-Home Messages

References

**Test Your Knowledge** 

# Paragangliomas of the head and neck region:

- □ are mostly parasympathetic (as opposed to sympathetic)
- □ are generally secretory
- □ often display flow voids at MRI
- □ have a characteristic salt and pepper appearance

(multiple answers can be correct)

<?> ANSWER

### / Test Your Knowledge



#### CHAPTER OUTLINE:

Anatomy

**Anatomical Variants** 

Diagnostic Imaging Techniques

Inflammatory and Infectious Lesions

Malignant Tumours

**Benign Tumours** 

Trauma

**Congenital Lesions** 

Take-Home Messages

References

**Test Your Knowledge** 

# Paragangliomas of the head and neck region:

- are mostly parasympathetic (as opposed to sympathetic)
- □ are generally secretory
  - often display flow voids at MRI
  - have a characteristic salt and pepper appearance

<?> QUESTION

#### MODERN RADIOLOGY

### / Test Your Knowledge



#### CHAPTER OUTLINE:

Anatomy

Anatomical Variants

Diagnostic Imaging Techniques

Inflammatory and Infectious Lesions

Malignant Tumours

Benign Tumours

Trauma

**Congenital Lesions** 

Take-Home Messages

References

**Test Your Knowledge** 

## Regarding thyroglosal duct cysts:

- □ They are rare congenital neck cysts
- □ Typically present in adulthood
- □ Are typically located in the midline
- □ The majority are located in the foramen caecum

<?> ANSWER

#### MODERN RADIOLOGY

### / Test Your Knowledge



#### CHAPTER OUTLINE:

Anatomy

**Anatomical Variants** 

Diagnostic Imaging Techniques

Inflammatory and Infectious Lesions

Malignant Tumours

Benign Tumours

Trauma

**Congenital Lesions** 

Take-Home Messages

References

**Test Your Knowledge** 

## Regarding thyroglosal duct cysts:

- □ They are rare congenital neck cysts
- □ Typically present in adulthood
- Are typically located in the midline
- □ The majority are located in the foramen caecum

<?> QUESTION

Test Your Knowledge

#### Head and Neck Imaging

#### CHAPTER OUTLINE:

Anatomy

Anatomical Variants

Diagnostic Imaging Techniques

Inflammatory and Infectious Lesions

**Malignant Tumours** 

**Benign Tumours** 

Trauma

**Congenital Lesions** 

Take-Home Messages

References

**Test Your Knowledge** 

# Regarding imaging of vestibulocochlear schwannomas:

- Vestibular schwannomas have to be evaluated with CT and MRI
- □ MRI is unable to distinguish the vestibulocochlear nerve from the seventh cranial nerve
- □ Contrast enhanced MRI is the gold standard imaging technique
- The presence of bilateral vestibulocochlear schwannomas is pathognomonic for neurofibromatosis type 1

<?> ANSWER

Test Your Knowledge

#### Head and Neck Imaging

#### CHAPTER OUTLINE:

Anatomy

Anatomical Variants

Diagnostic Imaging Techniques

Inflammatory and Infectious Lesions

**Malignant Tumours** 

**Benign Tumours** 

Trauma

**Congenital Lesions** 

Take-Home Messages

References

**Test Your Knowledge** 

# Regarding imaging of vestibulocochlear schwannomas:

- Vestibular schwannomas have to be evaluated with CT and MRI
- □ MRI is unable to distinguish the vestibulocochlear nerve from the seventh cranial nerve
- Contrast enhanced MRI is the gold standard imaging technique
- The presence of bilateral vestibulocochlear schwannomas is pathognomonic for neurofibromatosis type 1



All material used (including intellectual property and illustration elements) either originates from the authors, the authors were entitled to use the material by applicable law or have obtained a transferable license from the copyright holder.